SECOND EDITION

Visual Diagnosis in Emergency and Critical Care Medicine



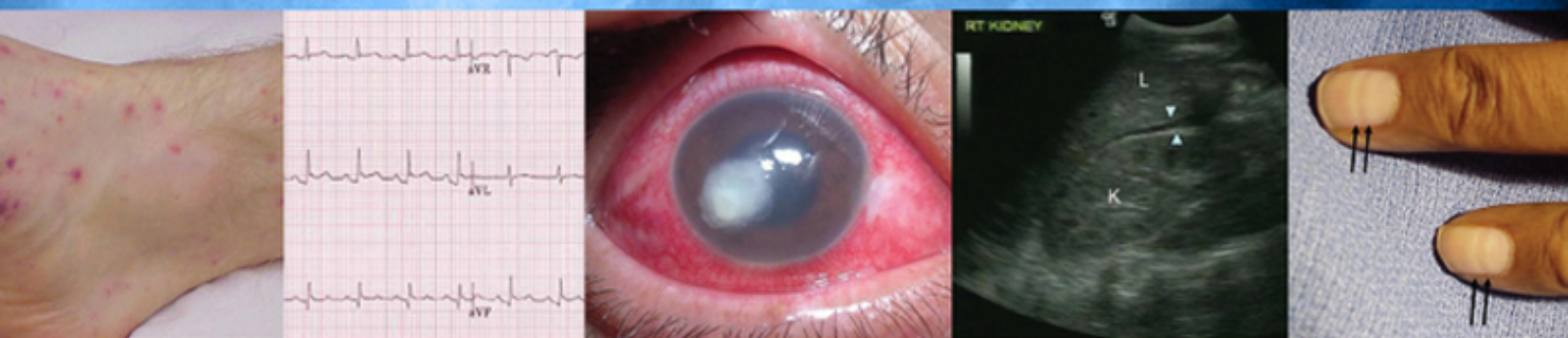

EDITED BY

Christopher Holstege, Alexander Baer,
Jesse Pines, William Brady

Table of Contents

Cover

Dedicated

Title page

Copyright page

List of contributors

Foreword

Preface

Illustration credits

Part I: Case Presentations and Questions

CASE 1 Slash Wound to the Neck

CASE 2 “I’ve Got Blood in My Eye”

CASE 3 Forearm Fracture After Falling

CASE 4 A Neonate with Fever and Rash

CASE 5 A Missing Button Battery

CASE 6 Anorexia, Hair Loss, and Fingernail Bands

CASE 7 Wide Complex Tachycardia in a Young Adult

CASE 8 Wide Complex Tachycardia in an Older Male Patient

CASE 9 Muscle Spasms Following a Spider Bite

CASE 10 Necrotic Skin Lesion

CASE 11 Intense Pain Following High-pressure Injection Injury

CASE 12 Prenatal Vitamin Overdose

CASE 13 Blurred Vision Following Yard Work

CASE 14 Foot Pain in a Gymnast

CASE 15 A Child with Bruises of Different Ages

CASE 16 Sudden Shortness of Breath after Removal of a Central Line

CASE 17 “My Eyes Are Yellow!”

CASE 18 Pleuritic Chest Pain in a Young Adult Male

CASE 19 Exposed During a Blizzard

CASE 20 FAST Evaluation of a Trauma Patient

CASE 21 Chest Pain with Sudden Cardiac Death

CASE 22 Wrist “Sprain” in a Child

CASE 23 Acute Eye Pain and Blurred Vision in an Elderly Female

CASE 24 Heel Pain Following a Fall

CASE 25 Confluent Rash on a Child

CASE 26 Bradycardia Following an Herbal Ingestion

CASE 27 A Pain-free Adult with Persistent T Wave Abnormalities

CASE 28 Caustic Ingestion with Cardiotoxic Effects

CASE 29 Chemical Eye Exposure

CASE 30 Acute Abdominal Pain in Pregnancy

CASE 31 Coma Following Head Trauma

CASE 32 Tongue Swelling in a Hypertensive Female

CASE 33 Purulent Eye Discharge in an Adult

CASE 34 Shoulder Pain Following Direct Blow

CASE 35 A Gagging Child

**CASE 36 Adult Male with a Sudden,
Severe Headache**

CASE 37 New Facial Droop

**CASE 38 Eye Pain After Tree Branch
Strike**

**CASE 39 An Elderly Woman with Groin
Pain**

CASE 40 Rash and Joint Pain in a Child

**CASE 41 Radiology Findings after
Laparoscopy**

**CASE 42 Postprandial Abdominal Pain
in an Elderly Woman**

**CASE 43 “Pink Eye” in a Contact Lens
Wearer**

CASE 44 Suspicious Hand Pain

CASE 45 Fever and Rash in a Child

CASE 46 An Alcoholic with Dyspnea

CASE 47 Dark Urine from an Immigrant

CASE 48 Chest Pain and Lead aVR ST Segment Elevation

CASE 49 Hand Pain after Striking a Wall

CASE 50 A Refugee with Skin Lesions

CASE 51 Pain out of Proportion to Examination

CASE 52 Leg Pain Following a Motor Vehicle Collision

CASE 53 Deformed Globe Following Trauma

CASE 54 Foot Pain Following Breaking

CASE 55 Lamp Oil Ingestion

CASE 56 Intermittent Abdominal Pain in a Female

CASE 57 Hallucinations in a Botanist

CASE 58 Altered Mental Status with an Abnormal Electrocardiogram

CASE 59 Fishing in the Stomach

CASE 60 Overdose-induced Boiled Lobster Skin

CASE 61 Back Pain Following a Fall

CASE 62 Painful Facial Rash

CASE 63 Intense Wrist Pain Following Trauma

CASE 64 Fever and Drooling in a Child

CASE 65 Syncope and Flank Pain in an Elderly Man

CASE 66 Get Them Undressed!

CASE 67 A “Blue Hue” Following Endoscopy

CASE 68 Acute-onset Blurred Vision

CASE 69 Elbow Pain in a Child After a Fall

CASE 70 Confusion, Anemia, and Abdominal Pain in a Toddler

CASE 71 A Ground-level Fall with Ankle Pain

CASE 72 Traumatic Eye Pain and Proptosis

CASE 73 Diffuse Ankle Pain Following a Fall

CASE 74 Rash Following Brush Fire

CASE 75 Abdominal Pain in a Trauma Victim

CASE 76 Skin Target Lesion

CASE 77 Chest Pain and a Confounding Electrocardiogram Pattern

CASE 78 Sudden Sedation in a Student

CASE 79 Skin Lesions in a Comatose Patient

CASE 80 Raccoon Eyes

CASE 81 Fall on an Outstretched Hand in a Young Adolescent

CASE 82 Eye Pain and Facial Swelling

CASE 83 Wrist Pain Following Fall on an Outstretched Hand

CASE 84 Rash on a Child with Epilepsy

CASE 85 Abdominal Pain in an Alcoholic

CASE 86 Chest Pain with Electrocardiographic ST Segment and T Wave Abnormalities

CASE 87 A Heroin Abuser with Multiple Skin Lesions

CASE 88 Chest Pain in a Middle-aged Male Patient with ST Segment Elevation

CASE 89 Fire Victim with Hoarseness

CASE 90 A Gardener with a Non-healing Rash

CASE 91 A Bite to the Leg in Tall Grass

CASE 92 An Elderly Man with Diffuse Facial Edema

CASE 93 Acute-onset Double Vision

CASE 94 Low Back Pain in a Car Accident Victim

CASE 95 Pain and Rash Following Contact with a Caterpillar

CASE 96 Moonshine-induced Basal Ganglion Necrosis and Metabolic Acidosis

CASE 97 A Rock Climber with Finger Pain, Swelling, and Redness

CASE 98 Vomiting and Syncope Following Ingestion of Ramps

CASE 99 Chest Pain and Subtle ST Segment Elevation

CASE 100 Herbalist with Bradycardia and Vision Changes

CASE 101 Painless Penile Ulcer

CASE 102 Hyperthermia, Autonomic Instability, and Confusion in a Traveler

CASE 103 An Immigrant with Neck Swelling

CASE 104 Eyelid Laceration Following a Brawl

CASE 105 Young Athlete with Back Pain

CASE 106 Chest Pain and Hypotension in an Adult Male Patient

CASE 107 Adult Male with Atraumatic Lower Back Pain and Leg Weakness

CASE 108 Facial Swelling in a Patient with Poor Dentition

CASE 109 Weakness and Bradycardia in an Elderly Female Patient

CASE 110 Lightning Strike Induced Skin Changes

Part II: Answers, Diagnoses, and Discussion

CASE 1 Slash Wound to the Neck

CASE 2 “I’ve Got Blood in my Eye”

CASE 3 Forearm Fracture After Falling

CASE 4 A Neonate with Fever and Rash

CASE 5 A Missing Button Battery

CASE 6 Anorexia, Hair Loss, and Fingernail Bands

CASE 7 Wide Complex Tachycardia in a Young Adult

CASE 8 Wide Complex Tachycardia in an Older Male Patient

CASE 9 Muscle Spasms Following a Spider Bite

CASE 10 Necrotic Skin Lesion

CASE 11 Intense Pain Following High-pressure Injection Injury

CASE 12 Prenatal Vitamin Overdose

CASE 13 Blurred Vision Following Yard Work

CASE 14 Foot Pain in a Gymnast

CASE 15 A Child with Bruises of Different Ages

CASE 16 Sudden Shortness of Breath after Removal of a Central Line

CASE 17 “My Eyes Are Yellow!”

CASE 18 Pleuritic Chest Pain in a Young Adult Male

CASE 19 Exposed During a Blizzard

CASE 20 FAST Evaluation of a Trauma Patient

CASE 21 Chest Pain with Sudden Cardiac Death

CASE 22 Wrist “Sprain” in a Child

CASE 23 Acute Eye Pain and Blurred Vision in an Elderly Female

CASE 24 Heel Pain Following a Fall

CASE 25 Confluent Rash on a Child

CASE 26 Bradycardia Following an Herbal Ingestion

CASE 27 A Pain-free Adult with Persistent T Wave Abnormalities

CASE 28 Caustic Ingestion with Cardiotoxic Effects

CASE 29 Chemical Eye Exposure

CASE 30 Acute Abdominal Pain in Pregnancy

CASE 31 Coma Following Head Trauma

CASE 32 Tongue Swelling in a Hypertensive Female

CASE 33 Purulent Eye Discharge in an Adult

CASE 34 Shoulder Pain Following Direct Blow

CASE 35 A Gagging Child

CASE 36 Adult Male with a Sudden, Severe Headache

CASE 37 New Facial Droop

CASE 38 Eye Pain After Tree Branch Strike

CASE 39 An Elderly Woman with Groin Pain

CASE 40 Rash and Joint Pain in a Child

CASE 41 Radiology Findings after Laparoscopy

CASE 42 Postprandial Abdominal Pain in an Elderly Woman

CASE 43 “Pink Eye” in a Contact Lens Wearer

CASE 44 Suspicious Hand Pain

CASE 45 Fever and Rash in a Child

CASE 46 An Alcoholic with Dyspnea

CASE 47 Dark Urine from an Immigrant

CASE 48 Chest Pain and Lead aVR ST Segment Elevation

CASE 49 Hand Pain after Striking a Wall

CASE 50 A Refugee with Skin Lesions

CASE 51 Pain out of Proportion to Examination

CASE 52 Leg Pain Following a Motor Vehicle Collision

CASE 53 Deformed Globe Following Trauma

CASE 54 Foot Pain Following Breaking

CASE 55 Lamp Oil Ingestion

CASE 56 Intermittent Abdominal Pain in a Female

CASE 57 Hallucinations in a Botanist

CASE 58 Altered Mental Status with an Abnormal Electrocardiogram

CASE 59 Fishing in the Stomach

CASE 60 Overdose-induced Boiled Lobster Skin

CASE 61 Back Pain Following a Fall

CASE 62 Painful Facial Rash

CASE 63 Intense Wrist Pain Following Trauma

CASE 64 Fever and Drooling in a Child

CASE 65 Syncope and Flank Pain in an Elderly Man

CASE 66 Get Them Undressed!

CASE 67 A “Blue Hue” Following Endoscopy

CASE 68 Acute-onset Blurred Vision

CASE 69 Elbow Pain in a Child After a Fall

CASE 70 Confusion, Anemia, and Abdominal Pain in a Toddler

CASE 71 A Ground-level Fall with Ankle Pain

CASE 72 Traumatic Eye Pain and Proptosis

CASE 73 Diffuse Ankle Pain Following a Fall

CASE 74 Rash Following Brush Fire

CASE 75 Abdominal Pain in a Trauma Victim

CASE 76 Skin Target Lesion

CASE 77 Chest Pain and a Confounding Electrocardiogram Pattern

CASE 78 Sudden Sedation in a Student

CASE 79 Skin Lesions in a Comatose Patient

CASE 80 Raccoon Eyes

CASE 81 Fall on an Outstretched Hand in a Young Adolescent

CASE 82 Eye Pain and Facial Swelling

CASE 83 Wrist Pain Following Fall on an Outstretched Hand

CASE 84 Rash on a Child with Epilepsy

CASE 85 Abdominal Pain in an Alcoholic

CASE 86 Chest Pain with Electrocardiographic ST Segment and T Wave Abnormalities

CASE 87 A Heroin Abuser with Multiple Skin Lesions

CASE 88 Chest Pain in a Middle-aged Male Patient with ST Segment Elevation

CASE 89 Fire Victim with Hoarseness

CASE 90 A Gardener with a Non-healing Rash

CASE 91 A Bite to the Leg in Tall Grass

CASE 92 An Elderly Man with Diffuse Facial Edema

CASE 93 Acute-onset Double Vision

CASE 94 Low Back Pain in a Car Accident Victim

CASE 95 Pain and Rash Following Contact with a Caterpillar

CASE 96 Moonshine-induced Basal Ganglion Necrosis and Metabolic Acidosis

CASE 97 A Rock Climber with Finger Pain, Swelling, and Redness

CASE 98 Vomiting and Syncope Following Ingestion of Ramps

CASE 99 Chest Pain and Subtle ST Segment Elevation

CASE 100 Herbalist with Bradycardia and Vision Changes

CASE 101 Painless Penile Ulcer

CASE 102 Hyperthermia, Autonomic Instability, and Confusion in a Traveler

CASE 103 An Immigrant with Neck Swelling

CASE 104 Eyelid Laceration Following a Brawl

CASE 105 Young Athlete with Back Pain

CASE 106 Chest Pain and Hypotension in an Adult Male Patient

CASE 107 Adult Male with Atraumatic Lower Back Pain and Leg Weakness

CASE 108 Facial Swelling in a Patient with Poor Dentition

CASE 109 Weakness and Bradycardia in an Elderly Female Patient

CASE 110 Lightning Strike Induced Skin Changes

Index

End User License Agreement

"To my wife Angela and to my 6 children (Erik, Elijah, Benjamin, Samuel, Noah, and Annalee) who routinely consent to my photographing their various ailments and injuries for inclusion in this book." CPH

"To my wife and children who have always supported and inspired me." ABB

"To my supportive family - Lori, Asher, and Molly." JMP

"My thanks and love to my family, King, Lauren, Anne, Chip, and Katherine." WJB

Visual Diagnosis in Emergency and Critical Care Medicine

EDITED BY

CHRISTOPHER P. HOLSTEGE MD

Division of Medical Toxicology
Department of Emergency Medicine
University of Virginia
Charlottesville, VA, USA

ALEXANDER B. BAER MD

Division of Medical Toxicology
Department of Emergency Medicine
University of Virginia
Charlottesville, VA, USA

JESSE M. PINES MD

Center for Health Care Quality
Department of Emergency Medicine and Health Policy
George Washington University
Washington, DC, USA

WILLIAM J. BRADY MD

Department of Emergency Medicine
University of Virginia
Charlottesville, VA, USA

SECOND EDITION

  **WILEY-BLACKWELL**
A John Wiley & Sons, Ltd., Publication

BMJ|Books

This edition first published 2011, © 2006, 2011 by Blackwell Publishing Ltd

BMJ Books is an imprint of BMJ Publishing Group Limited, used under licence by Blackwell Publishing which was acquired by John Wiley & Sons in February 2007. Blackwell's publishing programme has been merged with Wiley's global Scientific, Technical and Medical business to form Wiley-Blackwell.

Registered office: John Wiley & Sons, Ltd, The Atrium, Southern Gate, Chichester, West Sussex, PO19 8SQ, UK

Editorial offices: 9600 Garsington Road, Oxford, OX4 2DQ, UK

The Atrium, Southern Gate, Chichester, West Sussex, PO19 8SQ, UK

111 River Street, Hoboken, NJ 07030-5774, USA

For details of our global editorial offices, for customer services and for information about how to apply for permission to reuse the copyright material in this book please see our website at www.wiley.com/wiley-blackwell

The right of the author to be identified as the author of this work has been asserted in accordance with the UK Copyright, Designs and Patents Act 1988.

All rights reserved. No part of this publication may be reproduced, stored in a retrieval system, or transmitted, in any form or by any means, electronic, mechanical, photocopying, recording or otherwise, except as permitted by the UK Copyright, Designs and Patents Act 1988, without the prior permission of the publisher.

Designations used by companies to distinguish their products are often claimed as trademarks. All brand names and product names used in this book are trade names, service marks, trademarks or registered trademarks of their

respective owners. The publisher is not associated with any product or vendor mentioned in this book. This publication is designed to provide accurate and authoritative information in regard to the subject matter covered. It is sold on the understanding that the publisher is not engaged in rendering professional services. If professional advice or other expert assistance is required, the services of a competent professional should be sought.

The contents of this work are intended to further general scientific research, understanding, and discussion only and are not intended and should not be relied upon as recommending or promoting a specific method, diagnosis, or treatment by physicians for any particular patient. The publisher and the author make no representations or warranties with respect to the accuracy or completeness of the contents of this work and specifically disclaim all warranties, including without limitation any implied warranties of fitness for a particular purpose. In view of ongoing research, equipment modifications, changes in governmental regulations, and the constant flow of information relating to the use of medicines, equipment, and devices, the reader is urged to review and evaluate the information provided in the package insert or instructions for each medicine, equipment, or device for, among other things, any changes in the instructions or indication of usage and for added warnings and precautions. Readers should consult with a specialist where appropriate. The fact that an organization or Website is referred to in this work as a citation and/or a potential source of further information does not mean that the author or the publisher endorses the information the organization or Website may provide or recommendations it may make. Further, readers should be aware that Internet Websites listed in this work may have changed or disappeared between when this work was written and when it is read. No warranty may be created or

extended by any promotional statements for this work.
Neither the publisher nor the author shall be liable for any
damages arising herefrom.

ISBN: 978-1-444-333473

A catalogue record for this book is available from the British
Library.

This book is published in the following electronic formats:
ePDF 9781444397987; Wiley Online Library
9781444397994; ePub 9781444398007

List of contributors

Alexander B. Baer, MD

Assistant Clinical Professor
Division of Medical Toxicology
Department of Emergency Medicine
University of Virginia School of Medicine
Charlottesville, VA USA

Roger A. Band, MD

Assistant Professor
Hospital of the University of Pennsylvania
Philadelphia, PA, USA

Kevin S. Barlotta, MD

Assistant Professor and Assistant Program Director
Department of Emergency Medicine
Medical Director
Department of Critical Care Transport
University of Alabama at Birmingham, AL, USA

Mara L. Becker, MD, MSCE

Associate Professor of Pediatrics
University of Missouri Kansas City
Children's Mercy Hospitals and Clinics
Kansas City, MO, USA

Chris S. Bergstrom, MD, OD

Assistant Professor
Department of Ophthalmology
Emory University
Atlanta, GA, USA