# CLINICAL DENTISTRY DAILY REFERENCE GUIDE

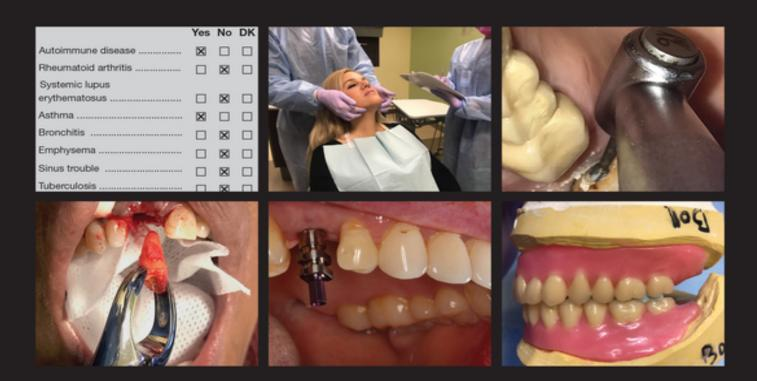

WILLIAM A. JACOBSON

# **Table of Contents**

Cover
<u>Title Page</u>
<u>Copyright Page</u>
About the Author
<u>Preface</u>
<u>Acknowledgments</u>
<u>List of Abbreviations</u>
<u>How to Read this Book</u>
1 Health History Treatment Modifications
Real-Life Clinical Questions
<u>Relevance</u>
<u>Treatment Planning</u>
ADA Health History Form
General Guidelines
<u>Demographic Data</u>
<u>Dental Information</u>
<u>Medical History</u>
<u>Alphabetized Conditions with Treatment</u>
<u>Modifications</u>
<u>Medications</u>
<u>Lab Values</u>
ASA Physical Status Classification System
<u>Medical Consultations</u>
<u>Charting Template</u>
<u>Clinical Pearls</u>
Real-Life Clinical Questions Answered

		_			
к	$\Delta$ 1	LΔT	וםי	$\mathbf{n}$	es
Τ,	ال	$\mathbf{L} \mathbf{C} \mathbf{I}$		$\mathbf{L}\mathbf{L}\mathbf{C}$	CO

# 2 Extraoral Exam, Intraoral Exam, and Oral Cancer Screening

**Real-Life Questions and Comments** 

Relevance

Purpose of the EOE, IOE, and OCS

**Oral Cancer** 

<u>Screening Frequency</u>

Armamentarium

<u>Procedural Steps</u>

<u>Detecting Oral Cancer Guide from the National Institute for Dental and Craniofacial Research (NIDCR)</u>

Adjunctive Technologies

The American Dental Association Evidence-Based Clinical Practice Guideline for the Evaluation of Potentially Malignant Disorders in the Oral Cavity

**Referral** 

<u>Informed Refusal</u>

Clinical Pearls: Tips

Real-Life Questions and Comments Answered

<u>References</u>

3 Radiographs and Interpretation

Real-Life Clinical Questions

Relevance

Types of Radiographs

Treatment Planning

<u>Informed Consents</u>

**Procedural Steps** 

Radiographic Interpretation
Panoramic Anatomy
<u>Periapical Anatomy</u>
<u>Referrals</u>
<u>Charting Template</u>
Billing Clarifications
<u>Clinical Pearls</u>
Real-Life Clinical Questions Answered
<u>References</u>
4 Treatment Planning
Real-Life Clinical Questions
Relevance
<u>Treatment Planning Phases</u>
Special Sequencing Considerations
Tooth Replacement Options
Pediatric Treatment Planning
Referrals
Treatment Plan, Refusal, and Informed Consent
<u>Forms</u>
<u>Charting Template</u>
<u>Clinical Pearls</u>
Real-Life Clinical Questions Answered
<u>References</u>
5 Preventive Dentistry
Real-Life Clinical Questions
Relevance
<u>Treatment Planning</u>
<u>Armamentarium</u>

Clinical/Radiographic Exam
Caries Management by Risk Assessment (CAMBRA)
Oral Hygiene Instructions
Nutritional Counseling
<u>Tobacco Cessation</u>
<u>Procedural Steps</u>
Erosion, Abrasion, and Attrition Prevention
<u>Xerostomia</u>
Thumb-sucking and Pacifiers
Sports Injuries
<u>Clinical Pearls</u>
Real-Life Clinical Questions Answered
References
<u>6 Periodontics</u>
Real-Life Clinical Questions
<u>Relevance</u>
What is Periodontal Disease?
<u>Diagnosis: New Classification of Periodontitis</u>
What Is a Periodontal Abscess?
The Periodontal-Systemic Connection
Radiographic Findings (see also Chapter 3)
<u>Treatment Planning</u>
<u>Armamentarium</u>
<u>Procedural Steps</u>
<u>Prognosis</u>
<u>Charting Template</u>
Clinical Pearls

Real-Life Clinical Questions Answered

<u>References</u>
7 Operative Dentistry
Real-Life Clinical Questions
<u>Relevance</u>
Clinical and Radiographic Exam
Treatment Planning
<u>Informed Consent</u>
<u>Armamentarium</u>
<u>Procedural Steps</u>
<u>Tips for Getting Good Anatomy</u>
<u>Postoperative Instructions</u>
<u>Clinical Pearls</u>
Real-Life Clinical Questions Answered
<u>References</u>
8 Endodontics
Real-Life Clinical Scenarios
<u>Relevance</u>
Clinical and Radiographic Exam
<u>Diagnostic Testing</u>
<u>Diagnostic Terminology (Figure 8.6)</u>
Formulation of Pulpal and Periradicular Diagnoses
( <u>Figure 8.7)</u>
<u>Types of Tooth Fractures</u>
<u>Treatment Type and Indications</u>
AAE Endodontic Case Difficulty Assessment Form
and Guidelines (Figure 8.8)
<u>Treatment Planning (Table 8.7)</u>
Referral to an Endodontist

**Informed Consent** 

<u>Armamentarium</u>
<u>Dental Materials</u>
Endodontic Access
Rules of Symmetry
Teeth and Relevant Information (Table 8.10)
<u>Procedural Steps</u>
<u>Postoperative Instructions</u>
Procedural Accidents
<u>Charting Template</u>
<u>Clinical Pearls</u>
Real-Life Clinical Scenarios Answered
References
9 Oral Surgery
Real-Life Clinical Questions
<u>Relevance</u>
Clinical and Radiographic Exam
<u>Treatment Planning (Table 9.2)</u>
<u>Informed Consent</u>
<u>Armamentarium (Table 9.3)</u>
Extraction Steps
Extraction Postoperative Instructions
<u>Charting Template</u>
<u>Clinical Pearls</u>
Real-Life Clinical Questions Answered
References
10 Toothaches
Real-Life Questions, Concerns, and Comments
Relevance

<u>Treatment Planning</u>
Dental Trauma Armamentarium
Nonodontogenic Toothaches (Referred Pain)
<u>Teledentistry and Toothaches</u>
<u>Clinical Pearls</u>
Real-Life Questions, Concerns, and Demands
Answered
References
11 Crown and Bridge
Real-Life Clinical Scenarios
Relevance
Clinical and Radiographic Exam
<u>Treatment Planning Considerations</u>
<u>Referrals</u>
<u>Consents</u>
Shade Selection
<u>Procedural Steps</u>
<u>Alternative Steps</u>
<u>Lab Prescriptions</u>
<u>Postoperative Instructions</u>
<u>Clinical Pearls</u>
Real-Life Clinical Scenarios Answered
<u>References</u>
12 Complete Dentures
Real-Life Clinical Questions
<u>Relevance</u>
<u>Setting Realistic Expectations</u>
Clinical and Radiographic Exam

<u>Treatment Planning</u>
Consent Forms
Complete Denture Procedural Steps
Teeth Setting Guidelines
Related Procedural Steps
<u>Lab Prescriptions</u>
<u>Postoperative Instructions</u>
<u>Complete Denture Instructions</u>
<u>Troubleshooting</u>
Miscellaneous Advice
Real-Life Clinical Questions Answered
<u>References</u>
13 Removable Partial Dentures
Real-Life Clinical Scenarios
<u>Relevance</u>
<u>Setting Patients' Expectations</u>
Clinical and Radiographic Exam
<u>Treatment Planning</u>
Kennedy Classification and Relevant Terms
<u>Procedural Steps</u>
<u>Lab Prescriptions</u>
<u>Postoperative Instructions</u>
<u>Clinical Pearls</u>
Real-Life Clinical Scenarios Answered
<u>References</u>
14 Implant Crowns
Real-Life Clinical Questions
<u>Relevance</u>

<b>Treatment</b>	Planning
	3

Referral to an Oral and Maxillofacial Surgeon or a Periodontist

<u>Discussion with the Oral and Maxillofacial Surgeon</u> <u>or a Periodontist</u>

**Implant Parts to Order** 

**Procedural Steps** 

**Lab Prescriptions** 

Follow-Up

Maintenance

**Clinical Pearls** 

Real-Life Clinical Questions Answered

Patient's Request

References

#### 15 Occlusal Guards

Real-Life Comments and Questions

**Relevance** 

TMD Terminology

Occlusal Guards and TMD

The Patient Interview

Clinical and Radiographic Exam

**Treatment Planning** 

Referrals

**Informed Consent** 

Oral Appliances: Indications and Types

Maxillary Versus Mandibular Arch

<u>Procedural Steps for Occlusal Guards, Dual Flat</u> <u>Plane Occlusal Appliances, Athletic Mouthguards,</u> <u>and QuickSplints</u>

<u>Lab Prescriptions</u>
<u>Postoperative Instructions</u>
TMD Self-Care Tips (Adjunctive Treatment)
<u>Clinical Pearls</u>
Real-Life Comments and Questions Answered
<u>References</u>
16 Dental Pharmacology
Real-Life Comments, Demands, and Questions
<u>Relevance</u>
Clinical and Radiographic Exam
<u>Informed Consent</u>
<u>ACIID</u>
Prescription Writing Advice
Adult Medications
<u>Pediatric Medications</u>
<u>Clinical Pearls</u>
Real-Life Comments, Demands, and Questions Answered
Patients' Demands and Questions
References
17 Pediatric Dentistry
Real-Life Clinical Questions and Scenarios
<u>Relevance</u>
Pediatric Medical History Form
Clinical and Radiographic Exam
<u>Teeth Eruption Charts</u>
Pediatric Treatment Planning
<u>Informed Consent</u>

Referrals to Specialists
Patient Management
Pediatric Local Anesthetic Tips
Pediatric Medication Dosages
<u>Procedural Steps</u>
Stainless Steel Crowns and Strip Crowns
Lab Prescriptions for Space Maintainers
<u>Postoperative Instructions</u>
<u>Documentation</u>
Real-Life Clinical Questions and Scenarios  Answered
References
18 Nitrous Oxide and Oxygen Sedation
Real-Life Questions and Comments
<u>Relevance</u>
<u>Introduction</u>
<u>Indications and Contraindications</u>
Signs and Symptoms of Optimal Sedation
Signs and Symptoms of Oversedation
<u>Armamentarium</u>
<u>Informed Consent</u>
Procedural Steps for Nitrous Sedation
<u>Postoperative Instructions</u>
<u>Charting Template</u>
<u>Clinical Pearls</u>
Real-Life Questions and Comments Answered
References
Appendix A: International Association of Dental Traumatology Guidelines
Tradification y Guidelines

Fractures and Luxations of Permanent Teeth[1]
Avulsion of Permanent Teeth (Adapted from Fouad
<u>et al. [2])</u>
<u>Injuries in the Primary Dentition [3]</u>
<u>References</u>
<u>Appendix B: Basic Life Support</u>
<u>Relevance</u>
Radiographic Exam
American Heart Association CPR Techniques for the
BLS Provider
Recipe for Life
<u>Team Dynamics</u>
<u>Additional Notes</u>
<u>Prognosis</u>
<u>Dental-Related Tips</u>
<u>Miscellaneous</u>
References
Appendix C: Evidence-based Dentistry Pyramid
Relevance
References
Appendix D: Ergonomics for the Dentist, Patient, and
<u>Dental Assistant</u>
<u>Dentist</u>
<u>Patient</u>
<u>Dental Assistant</u>
<u>Reference</u>
Appendix E: "CAMBRA" CAries Management By Risk
Assessment *
<u>Background</u>

Low Risk

**Moderate Risk** 

High Risk

Extreme Risk

**Index** 

**End User License Agreement** 

# **List of Tables**

# Chapter 1

<u>Table 1.1 Treatment planning phases related to health history.</u>

<u>Table 1.2 Cancer treatment type and dental</u> <u>modifications before, during, an...</u>

<u>Table 1.3 Questions to ask diabetics, rationale, and treatment modification...</u>

<u>Table 1.4 Indications for antibiotic prophylaxis for the prevention of infe...</u>

<u>Table 1.5 HIV/AIDS tests and treatment modifications.</u>

<u>Table 1.6 Blood pressure readings protocol.</u>

Table 1.7 Drugs and nursing safety.

<u>Table 1.8 Pregnancy and dental treatment.</u>

<u>Table 1.9 Transplants and dental treatment</u> <u>modifications.</u>

Table 1.10 Vitals summary.

Table 1.11 Medications and precautions.

Table 1.12 Lab test information.

#### Chapter 2

<u>Table 2.1 Site-specific additional considerations</u> <u>during the EOE/IOE/OCS....</u>

## Chapter 3

<u>Table 3.1 Recommendations for prescribing dental</u> <u>radiographs.</u>

Table 3.2 Periapical anatomy.

#### Chapter 4

Table 4.1 Treatment planning phases.

<u>Table 4.2 Special sequencing considerations.</u>

<u>Table 4.3 Tooth replacement options.</u>

#### Chapter 5

Table 5.1 Treatment planning phases.

# Chapter 6

<u>Table 6.1 Treatment planning phases related to periodontal treatment.</u>

<u>Table 6.2 Indications and periodontal maintenance</u> <u>recall frequency.</u>

<u>Table 6.3 Armamentarium for periodontal</u> <u>treatment.</u>

Table 6.4 Periodontal prognosis.

Table 6.5 Healing results after SRP.

#### Chapter 7

<u>Table 7.1 Treatment planning phases related to operative dentistry.</u>

# Chapter 8

Table 8.1 An example of diagnostic testing results.

<u>Table 8.2 Cold test false positives and false negatives.</u>

<u>Table 8.3 Electric pulp test: range of normal responses.</u>

<u>Table 8.4 Electric pulp test: false positives and false negatives.</u>

<u>Table 8.5 Types of tooth fractures.</u>

<u>Table 8.6 Treatment type and indications.</u>

<u>Table 8.7 Treatment planning phases related to</u> endodontic treatment.

Table 8.8 Clamp sizes for teeth.

Table 8.9 Rules of symmetry.

Table 8.10 Teeth and relevant information.

<u>Table 8.11 Summary of emergency treatments for teeth.</u>

<u>Table 8.12 Radiographs for nonsurgical root canal</u> treatment.

<u>Table 8.13 Prognosis based on radiolucency.</u>

# Chapter 9

<u>Table 9.1 Extraction case difficulty assessment.</u>

<u>Table 9.2 Treatment planning phases related to</u> extractions.

Table 9.3 Extraction armamentarium.

# Chapter 10

Table 10.1 Toothache checklist.

Table 10.2 Dental trauma checklist.

Table 10.3 Nonodontogenic toothache (referred pain).

<u>Table 10.4 Prioritization for scheduling dental</u> <u>emergencies.</u>

#### Chapter 11

<u>Table 11.1 Finish line placement: advantages and disadvantages.</u>

<u>Table 11.2 Crown material properties.</u>

Table 11.3 Crown reduction guidelines.

Table 11.4 Triple tray versus full arch impressions.

<u>Table 11.5 Crown/bridge material and cement types.</u>

<u>Table 11.6 Adjusting crown/bridge materials.</u>

#### Chapter 12

Table 12.1 Treatment planning.

#### Chapter 13

<u>Table 13.1 Removable appliance types: advantages and disadvantages.</u>

Table 13.2 Author's approach to RPD design.

<u>Table 13.3 Repairs, relines, repositions, additions, and what the lab needs...</u>

#### Chapter 14

<u>Table 14.1 Treatment planning phases related to dental implants.</u>

<u>Table 14.2 General measurement parameters for dental implants<sup>a</sup>.</u>

<u>Table 14.3 Cement- versus screw-retained implant</u> crown.

Table 14.4 Implant crown materials.

<u>Table 14.5 Impression technique indications.</u>

<u>Table 14.6 Open versus closed tray impression technique steps.</u>

Table 14.7 Implant crown delivery steps.

Table 14.8 Peri-implant diseases and conditions.

Table 14.9 Diagnosis and treatment for loose implant crowns.

#### Chapter 15

<u>Table 15.1 Treatment planning phases related to occlusal guards.</u>

Table 15.2 Oral appliances: indications and types.

<u>Table 15.3 Type of patient and lifetime expectancy of the appliance.</u>

#### Chapter 16

<u>Table 16.1 Prescription-strength fluoride</u> toothpaste.

Table 16.2 Chlorhexidine.

Table 16.3 Benzocaine.

Table 16.4 Lidocaine.

Table 16.5 Articaine.

Table 16.6 Mepivacaine.

Table 16.7 Bupivacaine.

Table 16.8 Cetacaine.

Table 16.9 Antibiotic drug information.

<u>Table 16.10 Antibiotic selection algorithm.</u>

Table 16.11 Amoxicillin premed.

Table 16.12 Clindamycin premed.

Table 16.13 Azithromycin premed.

Table 16.14 Ibuprofen.

Table 16.15 Acetaminophen.

<u>Table 16.16 Tramadol.</u>

<u>Table 16.17 Tylenol #3.</u>

Table 16.18 Norco.

<u>Table 16.19 Real-life pain management scenarios</u> and tips.

Table 16.20 Clotrimazole.

Table 16.21 Penciclovir.

Table 16.22 Valacyclovir.

Table 16.23 Triazolam.

<u>Table 16.24 Amoxicillin: pediatric dosage for dental abscess.</u>

Table 16.25 Amoxicillin: pediatric dosage for premed.

<u>Table 16.26 Clindamycin: pediatric dosage for dental abscess.</u>

<u>Table 16.27 Clindamycin: pediatric dosage for premed.</u>

<u>Table 16.28 Azithromycin: pediatric dosage for</u> dental abscess.

<u>Table 16.29 Azithromycin: pediatric dosage for premed.</u>

<u>Table 16.30 DEA and prescribing clarifications.</u>

#### Chapter 17

Table 17.1 Child-friendly words.

Table 17.2 Pulpal treatment for primary and immature permanent teeth.

<u>Table 17.3 Extraction forceps for primary teeth.</u>
<u>Table 17.4 Space maintainer scenarios.</u>

#### Chapter 18

Table 18.1 Armamentarium.

Table 18.2 Forms of sedation.

1

<u>Table A.1 Permanent teeth: treatment guidelines</u> <u>for enamel infractions.</u>

<u>Table A.2 Permanent teeth: treatment guidelines</u> <u>for uncomplicated crown frac...</u>

<u>Table A.3 Permanent teeth: treatment guidelines</u> <u>for uncomplicated crown frac...</u>

<u>Table A.4 Permanent teeth: treatment guidelines</u> <u>for complicated crown fractu...</u>

<u>Table A.5 Permanent teeth: treatment guidelines</u> <u>for uncomplicated crown-root...</u>

<u>Table A.6 Permanent teeth: treatment guidelines</u> <u>for complicated crown-root f...</u>

<u>Table A.7 Permanent teeth: treatment guidelines</u> <u>for root fractures.</u>

<u>Table A.8 Permanent teeth: treatment guidelines</u> <u>for alveolar fractures.</u>

<u>Table A.9 Permanent teeth: treatment guidelines</u> <u>for concussion injuries of t...</u>

<u>Table A.10 Permanent teeth: treatment guidelines</u> <u>for subluxation injuries of...</u>

<u>Table A.11 Permanent teeth: treatment guidelines</u> <u>for extrusive luxation inju...</u>

<u>Table A.12 Permanent teeth: treatment guidelines</u> <u>for lateral luxation injuri...</u>

<u>Table A.13 Permanent teeth: treatment guidelines for intrusive luxation inj...</u>

<u>Table A.14 Treatment guidelines for primary teeth:</u> enamel fractures.

<u>Table A.15 Treatment guidelines for primary teeth:</u> enamel-dentin fractures (...

<u>Table A.16 Treatment guidelines for primary teeth:</u> <u>complicated crown fractur...</u>

<u>Table A.17 Treatment guidelines for primary teeth:</u> crown-root fractures.

<u>Table A.18 Treatment guidelines for primary teeth:</u> root fractures.

<u>Table A.19 Treatment guidelines for primary teeth:</u> <u>alveolar fractures.</u>

<u>Table A.20 Treatment guidelines for primary teeth:</u> concussion.

<u>Table A.21 Treatment guidelines for primary teeth:</u> <u>subluxation.</u>

<u>Table A.22 Treatment guidelines for primary teeth:</u> <u>extrusive luxation.</u>

<u>Table A.23 Treatment guidelines for primary teeth:</u> <u>lateral luxation.</u>

<u>Table A.24 Treatment guidelines for primary teeth:</u> <u>intrusive luxation.</u>

<u>Table A.25 Treatment guidelines for primary teeth:</u> <u>avulsion.</u>

# **List of Illustrations**

# Chapter 1

<u>Figure 1.1 A sample health history form filled out by a patient. DK, Don't k...</u>

Figure 1.2 ADA Health History Form.

<u>Figure 1.3 Management of patients with prosthetic</u> <u>joints undergoing dental p...</u>

Figure 1.4 Dental treatment and INR ranges.

<u>Figure 1.5 ASA Physical Status Classification</u> <u>System.</u>

#### Chapter 2

<u>Figure 2.1 Palpation of the submandibular lymph</u> nodes during an extraoral ex...

<u>Figure 2.2 Armamentarium for the extraoral, intraoral, and oral cancer scree...</u>

<u>Figure 2.3 The patient's sunglasses, lipstick, and</u> scarf will have to be rem...

Figure 2.4 My systematic clockwise approach for examining (1) lips; (2) labi...

Figure 2.5 Lymph nodes.

Figure 2.6 Mallampati score.

Figure 2.7 Brodsky grading scale for tonsils.

Figure 2.8 NIDCR oral cancer guide.

<u>Figure 2.9 The ADA clinical practice guideline for the evaluation of potenti...</u>

<u>Figure 2.10 Vantage point to evaluate for any facial swelling.</u>

Figure 2.11 A small swelling noted on the gingiva adjacent to a severely dec...

<u>Figure 2.12 Applying pressure to the gingiva with the side of the explorer r...</u>

<u>Figure 2.13 The patient was asked to open her mouth. The tongue is obstructi...</u>

Figure 2.14 The same patient was told "Say aah" and to "yawn" for better vis...

<u>Figure 2.15 A periodontal probe adjacent to a soft tissue lesion as a refere...</u>

Figure 2.16 Check *every square inch* for abnormalities during the EOE/IOE/OCS...

#### Chapter 3

Figure 3.1 Evaluating restorations on a bitewings.

Figure 3.2 With your eyes, outline the clinical crown from the crestal bone ...

<u>Figure 3.3 Potential findings on the BW radiograph</u> (numbers refer to the lis...

Figure 3.4 With your eyes, outline the root(s) of the tooth (numbers corresp...

<u>Figure 3.5 Potential findings on the PA radiograph</u> (numbers refer to the lis...

<u>Figure 3.6 This image may appear as vertical bone loss initially, but the CE...</u>

<u>Figure 3.7 Subgingival calculus on every tooth and</u> root caries on the distal...

<u>Figure 3.8 Rendition of unsatisfactory restorations</u> (numbers refer to the li...

Figure 3.9 Subgingival decay on lingual of #14.

Figure 3.10 Recurrent decay on #12.

Figure 3.11 Crowns with recurrent decay.

Figure 3.12 Crowns with recurrent decay.

Figure 3.13 Example of distortion with PAs.

Figure 3.14 Evaluating crown/root ratios.

Figure 3.15 Periapical radiolucencies.

<u>Figure 3.16 Internal root resorption of #10.</u>

<u>Figure 3.17 External root resorption of upper and</u> lower incisors due to orth...

Figure 3.18 (a) Panoramic anatomy; (b) airway spaces. Key: 1, maxillary sinu...

Figure 3.19 At minimum, you must document all three parts of the tooth: the ...

Figure 3.20 Radiograph settings.

Figure 3.21 Difficult to see any radiographic caries.

Figure 3.22 Zoomed out and darkened, teeth #2 and #31 appear have O decay.....

Figure 3.23 Teeth #3 and #4 have deep cavities.

<u>Figure 3.24 By blocking out the decayed portion</u> with your hand (or in this c...

Figure 3.25 Voids in composite #2 MO and #3 MOD.

<u>Figure 3.26 Cotton tip applicator technique for preventing overlapping conta...</u>

<u>Figure 3.27 Always count the teeth when viewing radiographs: supernumerary a...</u>

Figure 3.28 Count the teeth: gemination.

<u>Figure 3.29 With braces you cannot determine if</u> there is interproximal decay...

Figure 3.30 Discoloration noted on the gingiva during oral cancer screening....

Figure 3.31 The BW confirms the cause of the discoloration, an amalgam tatto...

Figure 3.32 Radiation dosage chart.

Figure 3.33 Note the decay on teeth #2, #3, and #31.

Figure 3.34 Note the decay on teeth #2, #3, and #31 one year later.

<u>Figure 3.35 Checking for tooth fragments</u> <u>embedded in the lip.</u>

#### Chapter 4

<u>Figure 4.1 Useful visuals for communicating</u> <u>treatment plans with patients.</u>

Figure 4.2 An example of a treatment plan within the patient's chart note. A...

#### Chapter 5

<u>Figure 5.1 Example of some oral hygiene products.</u>

<u>Figure 5.2 Caries risk assessment form for patients aged 0–5 [4].</u>

<u>Figure 5.3 Caries risk assessment form for patients aged 6 through adult [5]...</u>

Figure 5.4 Caries self-management menu of options [5].

Figure 5.5 It can be overwhelming figuring out which oral hygiene products t...

<u>Figure 5.6 Demonstrate how to properly floss while</u> <u>the patient holds the mir...</u>

<u>Figure 5.7 Nonacidogenic or low-acidogenic</u> (cariostatic) foods.

<u>Figure 5.8 A knee-to-knee examination using a lap support.</u>

<u>Figure 5.9 UCSF dental center informed consent</u> <u>for silver diamine fluoride....</u>

<u>Figure 5.10 Silver diamine fluoride: UCSF protocol</u> <u>for arresting dental cari...</u>

<u>Figure 5.11 Be cautious with the USS and any burs on the handpieces. Prevent...</u>

Figure 5.12 The dental assistant can use the surgical suction to remove plaq...

<u>Figure 5.13 Take before and after photos with the intraoral camera for docum...</u>

Figure 5.14 Pull the lower lip out to catch the water when using the USS on ...

#### Chapter 6

<u>Figure 6.1 Finding a deep periodontal pocket</u> <u>during the comprehensive period...</u>

Figure 6.2 Staging and grading of periodontitis.

<u>Figure 6.3 Periodontal diagnosis flowchart. BOP, bleeding on probing; CAL, c...</u>

<u>Figure 6.4 Dentsply Cavitron SofTip Ultrasonic</u> <u>Implant Insert to prevent scr...</u>

Figure 6.5 Due to the heavy amounts of calculus, a full-mouth debridement is...

<u>Figure 6.6 Image taken immediately following a full-mouth debridement.</u>

#### Chapter 7

<u>Figure 7.1 Removing decay with the slow-speed</u> round bur until no more debris...

Figure 7.2 An occlusal view of an ideal Class II prep with labels.

Figure 7.3 An interproximal view of an ideal Class II prep with labels.

<u>Figure 7.4 A lingual view of an ideal Class II prep</u> with labels.

<u>Figure 7.5 Facial view of an ideal Class III prep</u> with labels.

<u>Figure 7.6 Interproximal view of an ideal Class III</u> <u>prep with labels.</u>

<u>Figure 7.7 Facial view of an ideal Class IV prepwith labels.</u>

Figure 7.8 Sunburst.

<u>Figure 7.9 Facial view of an ideal Class V prep with labels.</u>

<u>Figure 7.10 Interproximal view of an ideal Class V prep with labels.</u>

Figure 7.11 Creating a trough.

<u>Figure 7.12 One method of protecting the adjacent tooth when prepping.</u>

<u>Figure 7.13 Another method of protecting the adjacent tooth when prepping.</u>

<u>Figure 7.14 Always floss after placing a restoration to remove excess bondin...</u>

<u>Figure 7.15 A composite restoration without flush</u> margins has become a stain...

<u>Figure 7.16 Steps for a Class IV composite</u> restoration.

Figure 7.17 A clinical pearl for shaping and removing excess material when r...

Figure 7.18 Challenges faced with restoring a Class II on a tooth with a con...

Figure 7.19 The deep margin elevation technique used to restore tooth #21 DO...

<u>Figure 7.20 Radiographs taken at the recall exam</u> <u>may reveal unsatisfactory r...</u>

<u>Figure 7.21 Follow this sequence for restoring "kissing caries."</u>

<u>Figure 7.22 Pre-cured pieces of packable composite.</u>

Figure 7.23 A DO cavity preparation. While prepping the pulpal floor, decay ...

<u>Figure 7.24 One approach to protecting cold-</u> <u>sensitive teeth during a cavity ...</u>

<u>Figure 7.25 Articulating paper revealing the subtle anatomy on the maxillary...</u>

<u>Figure 7.26 Diagram of colors found on and inside</u> teeth.

<u>Figure 7.27 Note the difference between the color of the dentin on the pulpa...</u>

<u>Figure 7.28 Note the shadowing through the enamel at the proximal contact.</u>

#### Chapter 8

Figure 8.1 Color changes found on the pulpchamber floor of tooth #18 acting... <u>Figure 8.2 Food debris (along with saliva and bacteria) packed into the endo...</u>

<u>Figure 8.3 Periapical radiograph of tooth #14</u> <u>which was recently root canal ...</u>

Figure 8.4 Tooth #24 has a PARL.

<u>Figure 8.5 Determining if the patient responds to cold when the stimulus is ...</u>

<u>Figure 8.6 American Association of Endodontists</u> <u>Consensus Conference Recomme...</u>

<u>Figure 8.7 Formulation of pulpal and periradicular diagnoses [4].</u>

Figure 8.8 AAE Endodontic Case Difficulty Assessment Form and Guidelines....

<u>Figure 8.9 Winged #9 clamp should have the appearance of a butterfly flying ...</u>

Figure 8.10 A hand file being inserted into the canal.

<u>Figure 8.11 A rotary file being inserted into the canal.</u>

Figure 8.12 Endodontic access shapes.

<u>Figure 8.13 Size 10 hand file with retained pulpal tissue during a pulpectom...</u>

<u>Figure 8.14 Preoperative radiographic working length measurement.</u>

Figure 8.15 Using the Apex locator to determine the working length.

<u>Figure 8.16 EndoRing used to hold and measure</u> hand and rotary files.

<u>Figure 8.17 Warm vertical obturation. Placement of</u> the master cone with seal...

<u>Figure 8.18 Postoperative PA. Note that the "puff" of sealer should be preve...</u>

Figure 8.19 Note tooth #9 is discolored.

<u>Figure 8.20 Examples of portions of endodontic</u> reports with critical informa...

Figure 8.21 CBCT image on an endo report of a missed lingual canal.

<u>Figure 8.22 Always use rubber dam isolation for nonsurgical endodontic treat...</u>

# Chapter 9

<u>Figure 9.1 Before extracting a tooth a mirror check</u> is completed. This is an...

Figure 9.2 Always verify the entire tooth is out. One way is by holding the ...

Figure 9.3 Tooth #26 with severe bone loss (and external resorption of the a...

Figure 9.4 Root tip #8 with equigingival and subgingival decay.

<u>Figure 9.5 Tooth #29 with subcrestal decay that</u> required a surgical extracti...

<u>Figure 9.6 Tooth #29 with subcrestal decay that</u> required a surgical extracti...

Figure 9.7 Tooth #31 with subcrestal decay that required a surgical extracti...

Figure 9.8 Tooth #31 "banana"-shaped mesial root that required sectioning.