

LINDHE'S

SEVENTH EDITION

Clinical Periodontology and Implant Dentistry

EDITED BY

Tord Berglundh, William V. Giannobile,
Niklaus P. Lang, and Mariano Sanz

VOLUME

1



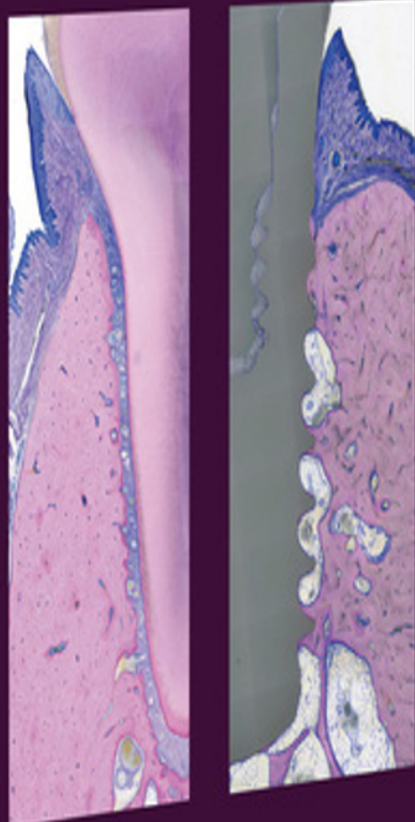

WILEY Blackwell

Lindhe's Clinical Periodontology and Implant Dentistry

Lindhe's Clinical Periodontology and Implant Dentistry

Seventh Edition

Edited by

Tord Berglundh

Department of Periodontology, Institute of Odontology,
The Sahlgrenska Academy at University of Gothenburg,
Gothenburg, Sweden

William V. Giannobile

Harvard School of Dental Medicine, Boston, MA, USA

Niklaus P. Lang

Department of Periodontology, School of Dental Medicine,
University of Bern, Bern, Switzerland

Mariano Sanz

Faculty of Odontology, ETEP (Etiology and Therapy of Periodontal
and Peri-Implant Diseases) Research Group, Complutense
University of Madrid, Madrid, Spain and Department of Periodontology,
Faculty of Dentistry, Institute of Clinical Dentistry,
University of Oslo, Oslo, Norway

WILEY Blackwell

Volume 1
BASIC CONCEPTS

This edition first published 2022
© 2022 by John Wiley & Sons Ltd
© 2015 by John Wiley & Sons Ltd
© 2003, 2008 by Blackwell Munksgaard
© 1983, 1989, 1997 by Munksgaard

All rights reserved. No part of this publication may be reproduced, stored in a retrieval system, or transmitted, in any form or by any means, electronic, mechanical, photocopying, recording or otherwise, except as permitted by law. Advice on how to obtain permission to reuse material from this title is available at <http://www.wiley.com/go/permissions>.

The right of Tord Berglundh, William V. Giannobile, Niklaus P. Lang and Mariano Sanz to be identified as the authors of the editorial material in this work has been asserted in accordance with law.

Registered Offices

John Wiley & Sons, Inc., 111 River Street, Hoboken, NJ 07030, USA
John Wiley & Sons Ltd, The Atrium, Southern Gate, Chichester, West Sussex, PO19 8SQ, UK

Editorial Office

9600 Garsington Road, Oxford, OX4 2DQ, UK

For details of our global editorial offices, customer services, and more information about Wiley products visit us at www.wiley.com.

Wiley also publishes its books in a variety of electronic formats and by print-on-demand. Some content that appears in standard print versions of this book may not be available in other formats.

Limit of Liability/Disclaimer of Warranty

The contents of this work are intended to further general scientific research, understanding, and discussion only and are not intended and should not be relied upon as recommending or promoting scientific method, diagnosis, or treatment by physicians for any particular patient. In view of ongoing research, equipment modifications, changes in governmental regulations, and the constant flow of information relating to the use of medicines, equipment, and devices, the reader is urged to review and evaluate the information provided in the package insert or instructions for each medicine, equipment, or device for, among other things, any changes in the instructions or indication of usage and for added warnings and precautions. While the publisher and authors have used their best efforts in preparing this work, they make no representations or warranties with respect to the accuracy or completeness of the contents of this work and specifically disclaim all warranties, including without limitation any implied warranties of merchantability or fitness for a particular purpose. No warranty may be created or extended by sales representatives, written sales materials or promotional statements for this work. The fact that an organization, website, or product is referred to in this work as a citation and/or potential source of further information does not mean that the publisher and authors endorse the information or services the organization, website, or product may provide or recommendations it may make. This work is sold with the understanding that the publisher is not engaged in rendering professional services. The advice and strategies contained herein may not be suitable for your situation. You should consult with a specialist where appropriate. Further, readers should be aware that websites listed in this work may have changed or disappeared between when this work was written and when it is read. Neither the publisher nor authors shall be liable for any loss of profit or any other commercial damages, including but not limited to special, incidental, consequential, or other damages.

Library of Congress Cataloging-in-Publication Data

Names: Berglundh, Tord, 1954– editor. | Giannobile, William V., editor. |
Lang, Niklaus Peter, editor. | Sanz, Mariano (Professor) editor.
Title: Lindhe's clinical periodontology and implant dentistry / edited by
Tord Berglundh, William V. Giannobile, Niklaus P. Lang, Mariano Sanz.
Other titles: Clinical periodontology and implant dentistry
Description: Seventh edition. | Hoboken : John Wiley & Sons, Inc., 2022. |
Preceded by Clinical periodontology and implant dentistry / edited by
Jan Lindhe and Niklaus P. Lang ; associate editors, Tord Berglundh,
William V. Giannobile, Mariano Sanz. 6th edition. 2015.
Identifiers: LCCN 2021028065 (print) | LCCN 2021028066 (ebook) | ISBN
9781119438885 (cloth) | ISBN 9781119438946 (adobe pdf) | ISBN
9781119438953 (epub)
Subjects: MESH: Periodontal Diseases | Dental Implantation | Dental
Implants
Classification: LCC RK667.I45 (print) | LCC RK667.I45 (ebook) | NLM WU
240 | DDC 617.6/93–dc23
LC record available at <https://lcn.loc.gov/2021028065>
LC ebook record available at <https://lcn.loc.gov/2021028066>

Cover Design: Wiley

Cover Image: Courtesy of Niklaus P. Lang

Set in 9.5/12pt Palatino by Straive, Pondicherry, India

Contents

Contributors, xvii

Preface, xxi

Volume 1: BASIC CONCEPTS

Part 1: Anatomy

1 Anatomy and Histology of Periodontal Tissues, 3

Dieter D. Bosshardt, Jan Lindhe, Niklaus P. Lang, and Maurício Araújo

Introduction, 3

Gingiva, 5

Anatomy, 5

Histology, 8

Periodontal ligament, 26

Root cementum, 31

Bone of the alveolar process, 35

Macroscopic anatomy, 35

Microscopic anatomy, 37

Blood supply of the periodontium, 41

Lymphatic system of the periodontium, 46

Nerves of the periodontium, 47

Acknowledgment, 49

2 Bone as a Living Organ, 50

Darnell Kaigler and William V. Giannobile

Introduction, 50

Development, 50

Intramembranous bone formation, 50

Endochondral bone formation, 52

Structure, 52

Osseous tissue, 52

Periosteal tissue, 54

Bone marrow, 56

Function, 57

Mechanical properties, 57

Metabolic properties, 58

Skeletal homeostasis, 59

Healing, 59

Disorders, 61

Conclusion, 66

Acknowledgments, 66

3 The Edentulous Ridge, 68

Maurício Araújo and Jan Lindhe

Clinical considerations, 68

Remaining bone in the edentulous ridge, 71

Classification of remaining bone, 72

Topography of the alveolar process, 73

From an alveolar process to an edentulous ridge, 74

Intra-alveolar processes, 74

Extra-alveolar processes, 81

Topography of the edentulous ridge: summary, 84

4 The Mucosa at Teeth and Implants, 86

Jan Lindhe, Tord Berglundh, Anton Sculean, and Niklaus P. Lang

Gingiva, 86

Dimensions of the supracrestal

attachment, 86

Dimensions of the buccal tissue, 86

Dimensions of the interdental papilla, 88

Peri-implant mucosa, 88

Dimensions of the supracrestal attachment, 89

Structure and composition, 93

Vascular supply, 94

Probing gingiva and peri-implant mucosa, 95

Dimensions of the buccal soft tissue at implants, 96

Dimensions of the papilla between teeth

and implants, 98

Dimensions of the “papilla” between adjacent

implants, 99

5 Osseointegration, 103

Niklaus P. Lang, Tord Berglundh, and

Dieter D. Bosshardt

Introduction, 103

Implant installation, 103

Tissue injury, 103

Wound healing, 104

Cutting and non-cutting implants, 104

Process of osseointegration, 107

Morphogenesis of osseointegration, 111

Overall pattern of implant integration, 111

Biopsy sample observations, 112

Part 2: Epidemiology

6 Epidemiology of Periodontitis, 119

Panos N. Papapanou and Ryan T. Demmer

Introduction, 119

Methodological issues, 119

Examination methods: index systems, 119

Assessment of inflammation of the periodontal tissues, 120

Assessment of loss of periodontal tissue support, 120

- Radiographic assessment of alveolar bone loss, 121
- Assessment of periodontal treatment needs, 121
- Periodontitis “case definition” in epidemiologic studies, 122
- Prevalence of periodontitis, 124
 - Periodontitis in adults, 124
 - Periodontitis in children and adolescents, 127
 - Periodontitis and tooth loss, 132
- Risk factors for periodontitis, 132
 - Introduction: definitions, 132
 - Measures of disease occurrence, 132
 - Measures of association, 133
 - Causal inference and causal models, 134
 - Non-modifiable background factors, 137
 - Environmental, acquired, and behavioral factors, 140
- Concluding remarks, 146
- 7 Epidemiology of Peri-Implant Diseases, 160**
Jan Derks, Cristiano Tomasi, and Tord Berglundh
 - Introduction, 160
 - Disease definition, 160
 - Case definition, 161
 - Peri-implant health, 161
 - Peri-implant mucositis, 162
 - Peri-implantitis, 162
 - Examination methods, 162
 - Prevalence of peri-implant diseases, 163
 - Extent and severity of peri-implantitis, 163
 - Peri-implantitis and implant loss, 165
 - Etiology of peri-implant diseases, 165
 - Risk factors for peri-implant diseases, 166
 - Peri-implant mucositis, 166
 - Peri-implantitis: risk factors related to the patient, 167
 - Peri-implantitis: risk factors related to the implant, 168
 - Concluding remarks, 169

Part 3: Microbiology

- 8 Dental Biofilms and Calculus, 175**
Philip D. Marsh, Mariano Sanz, Niklaus P. Lang, and Dieter D. Bosshardt
 - Introduction, 175
 - The human microbiome, 175
 - The oral microbiome, 176
 - The mouth as a microbial habitat, 176
 - Methods to determine the composition and function of the oral microbiome, 178
 - The development and composition of the oral microbiome, 178
 - Dental biofilm formation, 179
 - Conditioning film formation, 179
 - Reversible and more permanent attachment, 179
 - Co-adhesion, 181
 - Plaque maturation, 181
 - Detachment, 182
 - The significance of a biofilm and community lifestyle for microorganisms, 182
 - Benefits to the host of a resident oral microbiota., 183
 - Biofilms on implant surfaces, 184
 - Dental calculus, 186
 - Clinical appearance and distribution, 187
 - Calculus formation and structure, 188

- Attachment to tooth surfaces and implants, 189
- Calculus composition, 191
- Clinical implications, 191
- Conclusions, 192

9 Periodontal and Peri-Implant Infections, 196

- Mike Curtis, Lisa Heitz-Mayfield, and Mariano Sanz*
- Periodontal infections, 196
 - Introduction, 196
 - Microbiological techniques to study the periodontal microbiota, 198
 - Periodontal bacteria and virulence, 207
 - Microbial pathogenesis of periodontal disease, 210
- Peri-implant infections, 212
 - Introduction, 212
 - Peri-implant biofilm formation, 213
 - Surface characteristics of the implant/abutment, 213
 - Local oral environment, 217
 - Oral hygiene and accessibility, 218
 - Microbiota associated with peri-implant mucosal health, 218
 - Microbiota associated with peri-implant infections, 221
 - Periodontal and peri-implant microbiomes in health and disease, 223
 - Patients at risk for peri-implant infections, 224
- Acknowledgment, 225

Part 4: Host–Parasite Interactions

10 Pathogenesis of Gingivitis and Periodontitis, 235

- Gregory J. Seymour, Tord Berglundh, and Leonardo Trombelli*
- Introduction, 235
- Gingivitis, 237
 - Development of the homeostatic lesion, 237
 - The epithelial barrier, 241
- Factors influencing the pathogenesis of gingivitis, 242
 - Vascular response, 242
 - Cellular response, 243
 - Repair potential, 243
- Periodontitis, 244
 - Histopathology of periodontitis, 244
 - B cells in periodontitis, 246
 - Macrophages in periodontitis (M1 and M2), 248
- Conversion of gingivitis to periodontitis, 248
 - The Th1/Th2 paradigm, 249
 - Suppression of cell-mediated immunity, 249
 - T cells and homeostasis, 249
 - Cytokine profiles, 249
 - CD8 T cells, 250
- Control of the Th1/Th2 balance, 250
 - Genetics, 250
 - Innate immune response, 250
 - Nature of the antigen, 251
 - Nature of the antigen-presenting cell, 251
 - Hypothalamic–pituitary–adrenal axis and the sympathetic nervous system, 252
 - Treg/Th17 axis, 252
- Autoimmunity, 254
 - Natural killer T cells, 254
 - B-cell subsets, 254
- Connective tissue matrix destruction, 255
- Bone loss, 255
- Conclusion, 256

11 Systemic and Environmental Modifying Factors, 263

Evanthia Lalla and Panos N. Papapanou

Introduction, 263

Diabetes mellitus, 263

Mechanisms underlying the effect of diabetes on periodontitis, 263

Clinical presentation of the periodontal patient with diabetes, 266

Concepts related to patient management, 266

Tobacco smoking, 272

Mechanisms underlying the effect of smoking on periodontitis, 272

Clinical presentation of the periodontal patient who smokes, 273

Concepts related to patient management, 273

Obesity and nutrition, 276

Osteoporosis, 277

Stress, 278

12 Genetic Susceptibility to Periodontal Disease: New Insights and Challenges, 288

Arne S. Schaefer, Ubele van der Velden,

Marja L. Laine, and Bruno G. Loos

Introduction, 288

Evidence for the role of genetics in periodontitis, 289

Heritability, 290

Heritability of periodontitis among young people, 291

Heritability of periodontitis in adults, 291

Gene mutation of major effect on human disease and its association with periodontitis, 296

Identification of genetic risk factors

of periodontitis, 296

Sialic acid binding IG like lectin 5 (*SIGLEC5*) and other potential variants, 298

Defensin alpha-1 and -3 (*DEFA1A3*), 300

CDKN2B antisense RNA 1 (*CDKN2B-AS1*), 300

Miscellaneous genetic associations with periodontitis, 300

Epigenetic signatures, 300

From genetic disease susceptibility to improved oral care, 301

Part 5: Trauma from Occlusion

13 Effect of Load on Periodontal and Peri-Implant Tissues, 307

Jan Lindhe, Niklaus P. Lang, and Tord Berglundh

INTRODUCTION, 307

PART I: PERIODONTAL TISSUES, 307

Definition and terminology, 307

Occlusal trauma and plaque-associated periodontal disease, 308

Clinical trials, 308

Preclinical studies, 309

Plaque-associated periodontitis, 312

Conclusion, 314

PART II: PERI-IMPLANT TISSUES, 315

Orthodontic loading and alveolar bone, 315

Bone reactions to functional loading, 317

Excessive occlusal load on implants, 318

Static and cyclic loads on implants, 321

Load and loss of osseointegration, 322

Masticatory occlusal forces on implants, 322

Tooth-implant supported reconstructions, 324

Part 6: Periodontal Pathology

14 Non-Plaque-Induced Gingival Diseases, 331

Palle Holmstrup and Mats Jontell

Introduction, 331

Genetic/developmental disorders, 332

Hereditary gingival fibromatosis, 332

Specific infections, 333

Bacterial origin, 333

Viral origin, 333

Fungal origin, 337

Inflammatory and immune conditions, 339

Hypersensitivity reactions, 339

Autoimmune diseases of skin and mucous membranes, 342

Granulomatous inflammatory lesions (orofacial granulomatosis), 349

Reactive processes, 351

Epulis, 351

Neoplasms, 352

Premalignant (potentially malignant), 352

Malignancy, 353

Endocrine, nutritional, and metabolic diseases, 356

Vitamin deficiencies, 356

Traumatic lesions, 356

Physical/mechanical trauma, 357

Chemical (toxic) burn, 358

Thermal insults, 359

Gingival pigmentation, 359

15 Plaque-Induced Gingivitis, 368

Leonardo Trombelli, Roberto Farina, and Dimitris N. Tatakis

Clinical features of plaque-induced gingivitis, 368

Diagnostic criteria to assess a gingivitis lesion, 370

Diagnostic criteria to define and grade a gingivitis case, 373

Epidemiology of gingivitis, 374

Impact of gingivitis on patient-reported quality of life, 376

Impact of gingivitis on systemic inflammation, 376

Prognostic value of gingivitis, 378

Potential modifying factors of plaque-induced gingivitis, 378

Smoking, 378

Sex steroid hormones, 380

Malnutrition, 380

Specific systemic diseases and conditions, 380

Systemic drugs, 383

Local factors, 383

Prevention and management of plaque-induced gingivitis, 384

16 Current Classification of Periodontitis, 390

Panos N. Papapanou, Mariano Sanz, and Kenneth Kornman

Introduction, 390

A brief historical perspective: recently used periodontitis classification systems, 390

Need for the new classification, 392

Key concepts and ground rules of the new classification of periodontitis, 392

Assessment of Stage, 392

Assessment of grade, 396

Implementation of the current classification: clinical examples, 398

Interpretational challenges and “gray zones”, 405
 The value of the 2018 periodontitis classification, 406
 Acknowledgment, 406

17 Effect of Periodontal Diseases on General Health: Periodontal Medicine, 409

Francesco D’Aiuto, Filippo Graziani, Panos Papapanou, and James Beck

Introduction, 409
 Evidence of common biologic mechanisms, 411
 Oral microbiome, 412
 Systemic inflammation, 412
 Atherosclerotic vascular disease, 413
 Biologic mechanisms, 413
 Epidemiologic evidence, 413
 Diabetes mellitus, 422
 Biological mechanisms, 422
 Epidemiologic evidence, 423
 Adverse pregnancy outcomes, 425
 Biologic mechanisms, 425
 Epidemiologic evidence, 425
 Chronic renal disease, 426
 Biologic mechanisms, 426
 Epidemiologic evidence, 427
 Cognitive decline/dementia, 428
 Biologic mechanisms, 428
 Epidemiologic evidence, 428
 Cancer, 429
 Biologic mechanisms, 429
 Epidemiologic evidence, 429
 Conclusion, 430

18 Periodontitis and Systemic Diseases (Cardiovascular Disease and Diabetes): Biological Perspectives for Oral/Periodontal Implications, 439

Alpdogan Kantarci and Hatice Hasturk

Introduction, 439
 Plausibility of periodontal disease as a risk factor for diseases at distant tissues, 440
 Plausibility of systemic dissemination of oral bacteria, 441
 Inflammatory processes as a link between periodontal and systemic diseases, 442
 Biological plausibility of a link between periodontal diseases and cardiovascular diseases, 443
 Microbial factors, 443
 Host factors, 446
 Summary, 448
 Biological plausibility of a link between periodontal diseases and diabetes, 449
 Host factors, 449
 Microbial factors, 451
 Summary, 454
 Conclusion, 455

19 Abscesses, Necrotizing Lesions of the Periodontium, and Endo-Periodontal Lesions, 461

David Herrera and Magda Feres

Introduction, 461
 Abscesses in the periodontium, 462
 Periodontal abscess, 462
 Classification, 462
 Etiology, pathogenesis, and histopathology, 463
 Microbiology, 464

Diagnosis, 466
 Differential diagnosis, 467
 Why periodontal abscesses are relevant, 468
 Necrotizing periodontal diseases, 469
 What are necrotizing periodontal diseases, 469
 Classification, 469
 Etiology, pathogenesis, and histopathology, 470
 Predisposing factors, 470
 Diagnosis, 472
 Necrotizing gingivitis, 472
 Necrotizing periodontitis, 473
 Necrotizing stomatitis, 473
 Why necrotizing periodontal diseases are relevant, 473

Endo-periodontal lesions, 475
 Classification, 475
 Etiology, 476
 Microbiology, 476
 Pathogenesis and histopathology, 478
 Risk factors, 479
 Clinical presentation and diagnosis, 479
 Summary, 481

Part 7: Peri-Implant Pathology

20 Peri-Implant Mucositis and Peri-Implantitis, 491

Tord Berglundh, Jan Lindhe, and Niklaus P. Lang

Introduction, 491
 Healthy peri-implant mucosa, 491
 Peri-implant mucositis, 492
 Clinical features and diagnosis, 492
 Clinical models, 493
 Preclinical models, 494
 Peri-implantitis, 495
 Clinical features and diagnosis, 495
 Human biopsy material, 496
 Preclinical models, 498
 Conclusion, 501

Part 8: Tissue Regeneration

21 Periodontal Wound Healing and Regeneration, 505

Darnell Kaigler, Giulio Rasperini, Saso Ivanovski, and William V. Giannobile

Introduction, 505
 Wound healing: Outcomes and definitions, 506
 Wound healing biology, 508
 Phases of wound healing, 508
 Factors that affect healing, 509
 Periodontal wound healing, 509
 Healing after periodontal surgery, 511
 Advanced regenerative approaches to periodontal tissue reconstruction, 512
 Regenerative surgery, 512
 Guided tissue regeneration, 513
 Clinical applications of growth factors for use in periodontal regeneration, 514
 Cell therapy for periodontal regeneration, 515
 Gene therapeutics for periodontal tissue repair, 516
 Three-dimensional printed scaffolds for periodontal regeneration, 516
 Conclusion, 516
 Acknowledgments, 519

Volume 2: CLINICAL CONCEPTS

Contributors, xix

Part 9: Examination Protocols

22 Examination of Patients, 525

*Giovanni E. Salvi, Tord Berglundh, and
Niklaus P. Lang*

Patient's history, 525

Chief complaint and expectations, 525

Social and family history, 525

Dental history, 526

Oral hygiene habits, 526

History of tobacco use, 526

Medical history and medications, 526

Genetic testing before periodontal and implant
therapy, 526

Signs and symptoms of periodontal diseases and their
assessment, 526

Gingiva, 528

Keratinized mucosa at implant recipient sites, 529

Periodontal ligament and the root cementum, 529

Alveolar bone, 535

Diagnosis and classification of periodontitis, 535

Gingivitis, 536

Periodontitis, 536

Oral hygiene status, 538

Additional dental examinations, 538

Conclusion, 538

23 Diagnostic Imaging of the Periodontal and Implant Patient, 541

*Michael M. Bornstein, Kuofeng Hung, and
Dorothea Dagassan-Berndt*

Introduction, 541

Basic principles of diagnostic imaging in dental
medicine, 541

Modalities, 541

Radiation hazards and radiation dose protection, 547

Diagnostic imaging in periodontology, 550

General recommendations, 550

Future trends and developments, 556

Diagnostic imaging in oral implantology, 557

General recommendations for implant treatment
planning purposes, 557

Recommendations during and after implant
placement (follow-up), 561

Recommendations for special indications
and techniques, 565

Future trends and developments, 568

Conclusions and future outlook, 569

24 Patient-Specific Risk Assessment for Implant Therapy, 572

Giovanni E. Salvi and Niklaus P. Lang

Introduction, 572

Systemic factors, 572

Medical conditions, 572

Medications, 575

Age, 577

Growth considerations, 577

Untreated periodontitis and oral hygiene habits, 577

History of treated periodontitis, 577

Compliance with supportive therapy, 578

Tobacco use history, 579

Genetic susceptibility traits, 579

Conclusion, 579

Part 10: Treatment Planning Protocols

25 Treatment Planning of Patients with Periodontal Diseases, 587

*Giovanni E. Salvi, Niklaus P. Lang, and
Pierpaolo Cortellini*

Introduction, 587

Treatment goals, 587

Systemic phase (including smoking
counseling), 588

Initial phase (hygienic phase, infection control), 588

Corrective phase (additional
therapeutic measures), 588

Screening for periodontal disease, 588

Basic periodontal examination, 588

Diagnosis, 589

Treatment planning, 589

Initial treatment plan, 589

Pretherapeutic single tooth prognosis, 590

Case presentations, 592

Case presentation 1, 592

Case presentation 2, 596

Conclusion, 605

26 Systemic Phase of Therapy, 609

*Niklaus P. Lang, Iain Chapple, Christoph A.
Ramseier, and Hans-Rudolf Baur*

Introduction, 609

Protection of the dental team and their patients against
infectious diseases, 609

Protection of the patient's health, 610

Prevention of complications, 610

Infective endocarditis and its prevention, 610

Bleeding, 614

Cardiovascular incidents, 614

Allergic reactions and drug interactions, 614

Systemic diseases, disorders, or conditions influencing
pathogenesis and healing potential, 614

Specific medications: bisphosphonates as a threat
to implant therapy, 615

Control of anxiety and pain, 615

Tobacco use cessation counseling, 616

Tobacco use brief intervention, 616

Conclusion, 617

Part 11: Initial Periodontal Therapy (Infection Control)

27 Oral Hygiene Motivation, 621

Jeanie E. Suvan and Christoph A. Ramseier

Health behavior change counseling in periodontal
care, 621

The challenge, 622

Clinician-patient communication, 622

Evidence for health behavior change counseling, 624

Evidence in general health care, 624

Evidence in periodontal care, 624

Understanding health behavior change counseling, 625
 General principles, 626
 Giving advice, 626
 Agenda setting, 627
 Readiness ruler, 627
 Goal setting, planning, and self-monitoring, 628
 Technology to facilitate behavior change, 628
 The patient activation fabric, 628
 Band I: establish rapport, 629
 Band II: information exchange, 629
 Band III: closing, 630
 Ribbon A: communication style, 630
 Ribbon B: health behavior change tools, 630
 Case examples, 630
 Oral hygiene motivation I, 630
 Oral hygiene motivation II, 632
 Conclusion, 633

28 Mechanical Supragingival Plaque Control, 635

Fridus van der Weijden and Dagmar Else Slot

Importance of supragingival plaque removal, 635
 Self-performed plaque control, 637
 Brushing, 637
 Motivation, 638
 Oral hygiene instruction, 638
 Oral mHealth, 638
 Toothbrushing, 639
 Manual toothbrushes, 639
 Electric (powered) toothbrushes, 646
 Electrically active (ionic) toothbrush, 649
 Interdental cleaning, 650
 Dental floss and tape, 651
 Woodsticks, 652
 Rubber/elastomeric interdental cleaning sticks, 653
 Interdental brushes, 654
 Single-tufted/end-tufted brushes, 655
 Dental water jets/oral irrigators, 655
 Tongue cleaners, 657
 Foam brushes, swabs, or tooth towelettes, 658
 Dentifrices, 658
 Side effects, 659
 Brushing force, 659
 Toothbrush abrasion, 660
 Toothbrush contamination, 662
 Importance of instruction and motivation in mechanical plaque control, 662
 First session, 664
 Second session, 664
 Third and subsequent sessions, 664
 Conclusion, 664
 Acknowledgments, 664

29 Chemical Dental Biofilm Control, 680

David Herrera and Jorge Serrano

Rationale for supragingival biofilm control, 680
 Oral hygiene products, 681
 Mechanical biofilm control, 681
 Limitations of mechanical biofilm control, 681
 Chemical biofilm control, 682
 Mechanism of action, 682
 Categories of formulations, 682
 Ideal features, 682
 Evaluation of activity of agents for chemical biofilm control, 683
In vitro studies, 683

In vivo study models, 684
 Home-use clinical trials, 685

Active agents, 686
 Antibiotics, 686
 Enzymes: disruption of the biofilm, 686
 Enzymes: enhancement of the
 host defences, 686
 Amine alcohols, 686
 Detergents, 686
 Oxygenating agents, 687
 Metal salts: zinc salts, 687
 Metal salts: stannous fluoride, 687
 Metal salts: stannous fluoride with amine
 fluoride, 688
 Other fluorides, 688
 Natural products, 688
 Essential oils, 688
 Triclosan, 689
 Bisbiguanides, 691
 Quaternary ammonium compounds, 693
 Hexetidine, 694
 Povidone iodine, 694
 Other evaluated products, 694
 Future approaches, 695

Delivery formats, 695
 Mouth rinses, 695
 Dentifrices, 695
 Gels, 696
 Chewing gums, 696
 Varnishes, 696
 Lozenges, 696
 Irrigators, 696
 Sprays, 696
 Sustained-release devices, 696
 Selection of delivery format, 696
 Clinical indications for chemical plaque control:
 selection of agents, 697
 Single use, 697
 Short-term use for the prevention of dental biofilm
 formation, 698
 Short-term use for therapy, 698
 Long-term use for the prevention of dental biofilm
 formation, 699
 Long-term use for the prevention of other oral
 conditions, 700
 Conclusion, 701

30 Non-Surgical Therapy, 716

Jan L. Wennström and Cristiano Tomasi

Introduction, 716
 Goal of non-surgical pocket/root
 instrumentation, 716
 Debridement, scaling, and root planing, 717
 Instruments used for non-surgical pocket/root
 debridement, 717
 Hand instruments, 717
 Sonic and ultrasonic instruments, 720
 Air-polishing devices, 721
 Ablative laser devices, 721
 Approaches to subgingival debridement, 723
 Full-mouth instrumentation protocols, 723
 Full-mouth disinfection protocols, 723
 Clinical outcomes following various approaches
 to pocket/root instrumentation, 723
 Microbiologic outcomes following various approaches
 to pocket/root instrumentation, 725

Considerations in relation to selection of instruments and treatment approach, 726
 Selection of instruments, 726
 Selection of treatment approach, 727
 Re-evaluation following initial non-surgical periodontal treatment, 728
 Efficacy of repeated non-surgical pocket/root instrumentation, 729

31 Treatment of Acute Periodontal and Endo-Periodontal Lesions, 733

David Herrera and Magda Feres

Introduction, 733
 Treatment of periodontal abscesses, 733
 Control of the acute condition, 733
 Re-evaluation of treatment outcomes, 735
 Management of the pre-existing and/or residual lesion, 735
 Treatment of necrotizing periodontal diseases, 735
 Treatment of necrotizing periodontal diseases in moderately and/or short-term immunocompromised patients, 736
 Treatment of necrotizing periodontal diseases in continuously and severely immunocompromised patients, 737
 Treatment of endo-periodontal lesions, 737
 Prognosis of teeth with endo-periodontal lesions, 738
 Should endo-periodontal lesions with hopeless or poor prognosis be treated?, 739
 Steps in the management of an endo-periodontal lesion, 739

Part 12: Additional Therapy

32 Periodontal Surgery, 751

Mariano Sanz, Jan L. Wennström, and Filippo Graziani

Introduction, 751
 Techniques in periodontal surgery (historical perspective), 752
 Gingivectomy procedures, 752
 Flap procedures, 753
 Apically repositioned flap, 755
 Modified Widman flap, 757
 Distal wedge procedures, 758
 Osseous surgery, 760
 Techniques in periodontal surgery (current perspective), 763
 Objectives of surgical treatment, 763
 Indications for surgical treatment, 764
 Contraindications for periodontal surgery, 765
 Selection of the surgical technique, 766
 Instruments used in periodontal surgery, 767
 Step by step flap surgical procedure, 770
 Specific surgical interventions for papilla management, 779
 Papilla preservation flap, 779
 Modified papilla preservation technique, 779
 Simplified papilla preservation flap, 781
 Minimally invasive surgical techniques, 782
 Outcomes of surgical periodontal therapy, 784
 Histological healing, 784
 Clinical outcomes of surgical periodontal therapy, 786
 Factors affecting clinical healing, 790
 Conclusion, 791

33 Treatment of Furcation-Involved Teeth, 794

Søren Jepsen, Peter Eickholz, and Luigi Nibali

Anatomy, 794
 Diagnosis of furcation involvement, 796
 Clinical diagnosis of furcation involvement, 796
 Classification of furcation involvement, 797
 Distinction between class II and class III furcation involvement, 798
 The vertical dimension of furcation involvement, 798
 Radiographic diagnosis of furcation involvement, 799
 Furcations and risk of tooth loss, 800
 Treatment options, 801
 Non-surgical treatment, 801
 Corrective surgery in furcation defects, 802
 Decision making (clinical recommendations) in the surgical treatment of class II and III furcation defects, 813
 Long-term maintenance of teeth with furcation involvement, 815
 Tooth loss by vertical furcation component, 816

34 Non-Surgical Therapy of Peri-Implant Mucositis and Peri-Implantitis, 820

Lisa Heitz-Mayfield, Giovanni E. Salvi, and Frank Schwarz

Introduction, 820
 Non-surgical therapy of peri-implant mucositis, 821
 Assessment of the implant-supported prosthesis, 822
 Oral hygiene measures for self-performed biofilm removal, 823
 Professional mechanical debridement (supra- and submucosal calculus and biofilm removal), 825
 Adjunctive measures for peri-implant mucositis treatment, 825
 Non-surgical therapy of peri-implantitis, 827
 Professional mechanical debridement, 828
 Conclusion, 832

35 Surgical Treatment of Peri-Implantitis, 835

Tord Berglundh, Jan Derks, Niklaus P. Lang, and Jan Lindhe

Introduction and goals of surgical therapy, 835
 Implant surface decontamination, 837
 Pocket elimination/reduction procedures, 839
 Preclinical data, 840
 Clinical data, 841
 Reconstructive procedures, 843
 Preclinical data, 843
 Clinical data, 843
 Conclusion, 846

36 Systemic Antibiotics in Periodontal Therapy, 848

Magda Feres and David Herrera

Introduction, 848
 Microbiological basis for periodontal treatment, 849
 The long search for periodontal pathogens and the concept of beneficial species, 849
 Understanding the target: bacterial biofilms, 850
 Rationale for the use of adjunctive systemic antibiotics in periodontal treatment, 852
 Mechanical periodontal therapy and its limitations, 852
 Local versus systemic antimicrobials, 853

Systemic antibiotics in periodontal therapy, 853
 Should systemic antimicrobial therapy be aimed at specific pathogens?, 853
 Which antimicrobial(s) would provide the most predictable results? A historical perspective, 854
 Which antimicrobial(s) would provide the most predictable results? Weighting the evidence: clinical outcomes in randomized clinical trials and systematic reviews, 856
 Which antimicrobial(s) would provide the most predictable results? Microbiological impact, 857
 Which subjects would benefit most from systemic antimicrobial therapy?, 860
 Protocols of use of systemic antimicrobials in periodontics, 862
 Use of systemic antimicrobials: associated risks, 864
 Adverse events/reactions, 864
 Emergence of resistant strains/global increase in antibiotic resistance, 864
 Concluding remarks and recommendations for clinical practice, 865

37 Local Antimicrobial Delivery for the Treatment of Periodontitis and Peri-Implant Diseases, 876

Maurizio S. Tonetti and David Herrera

General principles of local drug delivery, 876
 Rationale of local drug delivery, 876
 Subgingival pharmacokinetics, 877
 Development of subgingival delivery devices, 878
 Antimicrobial effects of subgingival delivery devices, 878
 Local antimicrobial delivery for the treatment of periodontitis, 880
 Efficacy of subgingival delivery devices, 880
 Indications for locally delivered, sustained-release antimicrobials, 885
 Summary, 887
 Local antimicrobial delivery for the treatment of peri-implant diseases, 887
 Clinical rationale, 887
 Efficacy of subgingival delivery devices in peri-implant diseases, 887
 Indications for locally delivered, sustained-release antimicrobials in peri-implantitis, 887
 Summary, 888

Part 13: Reconstructive Therapy

38 Regenerative Periodontal Therapy, 895

Pierpaolo Cortellini and Maurizio S. Tonetti

Introduction, 895
 Classification and diagnosis of periodontal osseous defects, 895
 Clinical indications, 896
 Long-term effects and benefits of regeneration, 898
 Evidence for clinical efficacy and effectiveness, 903
 Patient, defect, and tooth prognostic factors, 907
 Patient factors, 907
 Defect factors, 908
 Tooth factors, 909
 Factors affecting the clinical outcomes in furcations, 910
 Relevance of the surgical approach, 910
 Surgical approach to intrabony defects, 912
 Papilla preservation flaps, 912

Postoperative regimen, 932
 Postoperative period and local side effects, 934
 Surgical and postsurgical morbidity, 934
 Barrier materials for regenerative surgery, 936
 Non-bioresorbable materials, 936
 Bioresorbable materials, 937
 Membranes for intrabony defects, 937
 Membranes for furcation involvement, 939
 Bone replacement grafts, 946
 Grafts for intrabony defects, 946
 Grafts for furcation involvement, 946
 Biologically active regenerative materials, 946
 Growth factors for intrabony defects, 947
 Growth factors for furcation involvement, 947
 Enamel matrix derivatives for intrabony defects, 948
 Enamel matrix derivatives for furcation involvement, 949
 Combination therapy, 949
 Combination therapy for intrabony defects, 949
 Combination therapy for furcation involvement, 953
 Root surface biomodification, 954
 Clinical potential and limits for regeneration, 954
 Clinical strategies, 955
 Clinical flowcharts, 958
 Conclusion, 960

39 Mucogingival Therapy: Periodontal Plastic Surgery, 970

Mariano Sanz, Jan L. Wennström, Massimo de Sanctis, and Anton Sculean

Introduction, 970
 Mucogingival conditions, 971
 Mucogingival condition without gingival recession, 972
 Gingival dimensions and periodontal health, 972
 Gingival augmentation, 974
 Mucogingival condition with gingival recessions, 979
 Diagnosis of gingival recessions, 984
 Treatment of gingival recessions, 987
 Root coverage procedures, 988
 Pedicle grafts, 990
 Pedicle soft tissue graft procedures combined with a barrier membrane, 996
 Healing of pedicle soft tissue grafts over denuded root surfaces, 996
 Use of free soft tissue graft procedures, 999
 Tunnel approaches for the treatment of gingival recessions, 1004
 The use of soft tissue substitutes for the treatment of gingival recessions, 1009
 Healing of free soft tissue grafts, 1009
 Selection of surgical procedure for root coverage, 1010
 Clinical outcomes of root coverage procedures, 1010
 Factors influencing the degree of root coverage, 1011
 Interdental papilla reconstruction, 1013
 Surgical techniques, 1013
 Crown-lengthening procedures, 1015
 Excessive gingival display, 1015
 Exposure of sound tooth structure, 1016
 Selection of the crown lengthening procedure, 1017
 Gingivectomy, 1017
 Apically positioned flaps, 1017
 Forced tooth eruption, 1020
 Gingival preservation at ectopic tooth eruption, 1022

Part 14: Surgery for Implant Installation

40 Timing of Implant Placement, 1035

Christoph H.F. Hammerle, Mauricio Araújo, and Jan Lindhe

Introduction, 1035

Type 1 placement as part of the same surgical procedure as and immediately following tooth extraction, 1036

Ridge alterations in conjunction with implant placement, 1036

Stability of implant, 1043

Type 2 placement: completed soft tissue coverage of the tooth socket, 1045

Type 3 placement: substantial bone fill has occurred in the extraction socket, 1046

Type 4 placement: alveolar process is healed following tooth loss, 1046

Clinical concepts, 1046

Aim of therapy, 1047

Success of treatment and long-term outcomes, 1049

Conclusion, 1049

Part 15: Reconstructive Ridge Therapy

41 Ridge Augmentation Procedures, 1055

Fabio Vignoletti, Darnell Kaigler, William V. Giannobile, and Mariano Sanz

Introduction: principles of alveolar bone regeneration, 1055

Promoting primary wound closure, 1056

Enhancing cell proliferation and differentiation, 1057

Protecting initial wound stability and integrity, 1057

Treatment objectives, 1058

Diagnosis and treatment planning, 1058

Patient, 1058

Defect classification, 1059

Bone augmentation therapies, 1060

Biologic principles of guided bone regeneration, 1060

Regenerative materials, 1061

Barrier membranes, 1061

Bone grafts and bone and soft tissue substitutes, 1062

Evidence-based results for ridge augmentation procedures, 1064

Alveolar ridge preservation, 1064

Bone regeneration at implants into fresh extraction sockets, 1065

Horizontal ridge augmentation, 1067

Ridge splitting/expansion, 1069

Vertical ridge augmentation, 1070

Emerging technologies, 1072

Growth factors, 1072

Cell therapy, 1073

Scaffolding matrices to deliver genes, proteins, and cells, 1074

Future perspectives, 1076

Conclusion, 1077

Acknowledgments, 1077

42 Maxillary Sinus Floor Augmentation, 1087

Gustavo Avila-Ortiz, Bjarni E. Pjetursson, and Niklaus P. Lang

The maxillary sinus, 1087

Options for the rehabilitation of the posterior edentulous maxilla, 1092

Maxillary sinus floor augmentation techniques, 1097

Surgical modalities, 1097

Presurgical examination and care, 1099

Healing dynamics, 1100

Maxillary sinus floor augmentation: lateral window approach, 1101

Maxillary sinus floor augmentation: transalveolar approach, 1112

Summary, 1117

Part 16: Occlusal and Prosthetic Therapy

43 Tooth-Supported Fixed Dental Prostheses, 1125

Jan Lindhe, Niklaus P. Lang, and Sture Nyman

Clinical symptoms of trauma from occlusion, 1125

Angular bony defects, 1125

Increased tooth mobility, 1125

Progressive (increasing) tooth mobility, 1125

Clinical assessment of tooth mobility (physiologic and pathologic tooth mobility), 1125

Treatment of increased tooth mobility, 1127

Situation 1, 1127

Situation 2, 1128

Situation 3, 1129

Situation 4, 1131

Situation 5, 1133

44 Implant-Supported Fixed Dental Prostheses, 1136

Ronald E. Jung, Franz J. Strauss, and Daniel S. Thoma

Introduction, 1136

Indications for implants in the posterior dentition, 1137

Therapeutic concepts at sites with sufficient bone quantity, 1137

Therapeutic concepts at sites with insufficient bone quantity, 1141

Diagnostics, 1146

Preoperative diagnostics in the posterior dentition, 1146

General considerations and decision-making for implants in the posterior dentition, 1148

Decision-making between implant-supported reconstruction and tooth-supported fixed dental prostheses, 1148

Provisional reconstructions, 1149

Loading concepts, 1150

Splinted versus single-unit restorations of multiple adjacent posterior implants, 1151

Type of reconstruction(s), 1152

Applied clinical concepts, 1154

Therapeutic concepts at sites with sufficient bone quantity, 1154

Therapeutic concepts at sites with insufficient bone quantity, 1163

Acknowledgment, 1166

45 Implants in the Zone of Esthetic Priority, 1171

Rino Burkhardt, Franz J. Strauss, and Ronald E. Jung

Introduction, 1171

Patient safety first: how to protect patients from avoidable harm?, 1172	
Understanding benefits and harms of implant treatments, 1172	
The gap between scientific evidence and what happens, 1174	
Transparent risk communication and shared decision-making programs, 1177	
Preoperative diagnostics, 1178	
Clinical measurements, 1178	
Image-guided diagnostics, 1179	
Visualization of prospective results for diagnostics and patient information, 1179	
Preoperative risk assessment, 1180	
Evaluation of alternative treatments and checklists, 1180	
Surgeon-related risk factors, 1182	
Provisional restorations and timing of the treatment sequences, 1183	
From tooth extraction to implant placement, 1183	
At implant placement with immediate provisionalization, 1185	
From implant placement to abutment connection, 1186	
From abutment connection to final crown/bridge placement, 1186	
New manufacturing techniques (CAD-CAM and 3D printing), 1188	
Surgical considerations when dealing with implants in the zone of esthetic priority, 1188	
Surgical aspects for undisturbed wound healing, 1188	
Incisions and flap design, 1189	
Clinical concepts for replacement of a single missing tooth, 1191	
Sites with no or minor tissue deficiencies, 1192	
Sites with extended tissue deficiencies, 1192	
Clinical concepts for replacement of multiple missing teeth, 1196	
Sites with minor tissue deficiencies, 1198	
Sites with severe tissue deficiencies, 1198	
Prosthetic reconstruction in the zone of esthetic priority, 1198	
Decision-making process: standardized versus customized abutments, 1198	
Decision-making process: all-ceramic versus porcelain-fused-to-metal reconstructions, 1203	
Adverse esthetic outcomes, 1204	
Origin, causes, and prevalence of adverse esthetic outcomes, 1204	
Clinical findings and classification of esthetic adverse outcomes, 1204	
Strategies for retreatment of esthetic adverse outcomes and clinical results, 1205	
Concluding remarks and perspectives, 1206	
Acknowledgments, 1207	
46 Technical Complications in Implant Dentistry, 1214	
Clark M. Stanford and Lyndon F. Cooper	
Introduction, 1214	
Implant fractures, 1215	
Implant complications, 1216	
Abutment and abutment screw complications, 1217	

Residual cement as a technical problem, 1219
Prosthesis attrition and fracture, 1220
Prevention of technical complications, 1223
Conclusion, 1224

Part 17: Orthodontics and Periodontics

47 Tooth Movement in the Periodontally Compromised Patient, 1229
Mariano Sanz and Conchita Martin
Introduction: biologic principles of orthodontic tooth movement, 1229
Periodontal and orthodontic diagnosis, 1231
Treatment planning, 1232
Periodontal considerations, 1233
Orthodontic considerations, 1233
Orthodontic treatment, 1237
Specific orthodontic tooth movements, 1238
Extrusion movements, 1238
Molar up-righting, 1241
Orthodontic tooth movements through cortical bone, 1241
Intrusive tooth movements, 1244
Orthodontic tooth movements and periodontal regeneration, 1247
Pathologic tooth migration, 1250
Multidisciplinary treatment of esthetic problems, 1250

Part 18: Supportive Care

48 Supportive Periodontal Therapy, 1261
Christoph A. Ramseier, Niklaus P. Lang, Janet Kinney, Jeanie E. Suvan, Giedrė Matulienė, and Giovanni E. Salvi
Introduction, 1261
Definition, 1262
Basic paradigms for the prevention of periodontal disease, 1262
Patients at risk for periodontitis without regular supportive periodontal therapy, 1264
Supportive periodontal therapy for patients with gingivitis, 1266
Supportive periodontal therapy for patients with periodontitis, 1266
Continuous multilevel risk assessment, 1267
Subject periodontal risk assessment, 1267
Conducting the patient's individual periodontal risk assessment, 1272
Tooth risk assessment, 1272
Site risk assessment, 1272
Objectives for supportive periodontal therapy, 1273
Determination of personalized supportive periodontal therapy intervals, 1273
Supportive periodontal therapy in daily practice, 1275
Examination, re-evaluation, and diagnosis, 1275
Motivation, re-instruction, and instrumentation, 1276
Treatment of re-infected sites, 1278
Polishing, fluorides, and determination of supportive periodontal therapy interval, 1278

Index, 1283

Contributors

Maurício Araújo

Department of Dentistry
State University of Maringá
Maringá
Paraná
Brazil

Gustavo Avila-Ortiz

Department of Periodontics
College of Dentistry
University of Iowa
Iowa City
IA
USA

Hans-Rudolf Baur

Department of Cardiology
Medical School
University of Bern
Bern
Switzerland

James Beck

Division of Comprehensive Oral Health/
Periodontology
Adams School of Dentistry
University of North Carolina
Chapel Hill
NC
USA

Tord Berglundh

Department of Periodontology
Institute of Odontology
The Sahlgrenska Academy at University of
Gothenburg
Gothenburg
Sweden

Michael M. Bornstein

Oral and Maxillofacial Radiology
Applied Oral Sciences & Community Dental Care
Faculty of Dentistry
The University of Hong Kong
Hong Kong SAR
China, and
Department of Oral Health & Medicine
University Center for Dental Medicine Basel UZB
University of Basel
Basel
Switzerland

Dieter D. Bosshardt

Department of Periodontology
School of Dental Medicine
University of Bern
Bern
Switzerland

Rino Burkhardt

Faculty of Dentistry
The University of Hong Kong
Hong Kong SAR
China, and
Clinic of Reconstructive Dentistry
University of Zurich
Zurich
Switzerland

Iain Chapple

Periodontal Research Group
School of Dentistry
University of Birmingham
Birmingham
UK

Lyndon F. Cooper

University of Illinois at Chicago
College of Dentistry
Chicago
IL
USA

Pierpaolo Cortellini

European Research Group on Periodontology
(ERGOPerio)
Genoa
Italy
and
Private Practice
Florence
Italy

Mike Curtis

Faculty of Dentistry
Oral and Craniofacial Sciences
King's College London
London
UK

Dorothea Dagassan-Berndt

Center for Dental Imaging
University Center for Dental Medicine Basel UZB
University of Basel
Basel
Switzerland

Francesco D'Aiuto

Periodontology Unit
UCL Eastman Dental Institute
London
UK

Ryan T. Demmer

Division of Epidemiology and Community Health
School of Public Health
University of Minnesota
Minneapolis
MN
USA

Jan Derks

Department of Periodontology
Institute of Odontology
The Sahlgrenska Academy at University of Gothenburg
Gothenburg
Sweden

Massimo de Sanctis

Department of Periodontology
Università Vita e Salute San Raffaele
Milan
Italy

Peter Eickholz

Department of Periodontology
Center of Dentistry and Oral Medicine (Carolinum)
Johann Wolfgang Goethe-University Frankfurt
am Main
Frankfurt am Main
Germany

Roberto Farina

Research Centre for the Study of Periodontal and
Peri-implant Diseases
University of Ferrara
Ferrara
Italy, and
Operative Unit of Dentistry
Azienda Unità Sanitaria Locale (AUSL)
Ferrara
Italy

Magda Feres

Department of Periodontology
Dental Research Division
Guarulhos University
Guarulhos
São Paulo
Brazil, and
The Forsyth Institute
Cambridge
MA
USA

William V. Giannobile

Harvard School of Dental Medicine
Boston
MA
USA

Filippo Graziani

Department of Surgical, Medical and Molecular
Pathology and Critical Care Medicine
University of Pisa
Pisa
Italy

Christoph H.F. Hämmeler

Clinic of Reconstructive Dentistry
Center of Dental Medicine
University of Zurich
Zurich
Switzerland

Hatice Hasturk

Forsyth Institute
Cambridge
MA
USA

Lisa Heitz-Mayfield

International Research Collaborative – Oral Health and
Equity
School of Anatomy, Physiology and Human Biology
The University of Western Australia
Crawley
WA
Australia

David Herrera

ETEP (Etiology and Therapy of Periodontal and
Peri-Implant Diseases) Research Group
Complutense University of Madrid
Madrid
Spain

Palle Holmstrup

Department of Periodontology
School of Dentistry
University of Copenhagen
Copenhagen
Denmark

Kuofeng Hung

Oral and Maxillofacial Radiology
Applied Oral Sciences & Community Dental Care
Faculty of Dentistry
The University of Hong Kong
Hong Kong SAR
China

Saso Ivanovski

School of Dentistry
The University of Queensland
Australia

Søren Jepsen

Department of Periodontology, Operative, and
Preventive Dentistry
Center of Oral, Dental, Maxillofacial Medicine
University of Bonn
Bonn
Germany

Mats Jontell

Oral Medicine and Pathology
Institute of Odontology
The Sahlgrenska Academy at University of Gothenburg
Gothenburg
Sweden

Ronald. E. Jung

Clinic of Reconstructive Dentistry
University of Zurich
Zurich
Switzerland

Darnell Kaigler

Department of Periodontics and Oral Medicine
University of Michigan School of Dentistry
and
Department of Biomedical Engineering
College of Engineering
Ann Arbor
MI
USA

Alpdogan Kantarci

Forsyth Institute
Cambridge
MA
USA

Janet Kinney

Department of Periodontics and Oral Medicine
University of Michigan School of Dentistry
Ann Arbor
MI
USA

Kenneth Kornman

Department of Periodontics and Oral Medicine
University of Michigan School of Dentistry
Ann Arbor
MI
USA

Marja L. Laine

Department of Periodontology
Academic Center for Dentistry Amsterdam (ACTA)
University of Amsterdam and Vrije Universiteit Amsterdam
Amsterdam
The Netherlands

Evanthia Lalla

Division of Periodontics
Section of Oral, Diagnostic, and Rehabilitation Sciences
Columbia University College of Dental Medicine
New York
NY
USA

Niklaus P. Lang

Department of Periodontology
School of Dental Medicine
University of Bern
Bern
Switzerland

Jan Lindhe

Department of Periodontology
Institute of Odontology
The Sahlgrenska Academy at University of Gothenburg
Gothenburg
Sweden

Bruno G. Loos

Department of Periodontology
Academic Center for Dentistry Amsterdam (ACTA)
University of Amsterdam and Vrije Universiteit
Amsterdam
Amsterdam
The Netherlands

Philip D. Marsh

Department of Oral Biology
School of Dentistry
University of Leeds
UK

Conchita Martin

Faculty of Odontology
Complutense University of Madrid
Madrid
Spain

Giedrė Matulienė

Private Practice
Zurich
Switzerland

Luigi Nibali

Department of Periodontology
Centre for Host–Microbiome Interactions
King's College London
Guy's Hospital
London
UK

Sture Nyman (deceased)

Department of Periodontology
Institute of Odontology
The Sahlgrenska Academy at University of Gothenburg
Gothenburg
Sweden

Panos N. Papapanou

Division of Periodontics
Section of Oral, Diagnostic, and Rehabilitation Sciences
Columbia University College of Dental Medicine
New York
NY
USA

Bjarni E. Pjetursson

Department of Reconstructive Dentistry
University of Iceland
Reykjavik
Iceland

Christoph A. Ramseier

Department of Periodontology
School of Dental Medicine
University of Bern
Bern
Switzerland

Giulio Rasperini

Department of Biomedical, Surgical, and Dental Sciences
Foundation IRCCS Ca' Granda Polyclinic
University of Milan
Milan
Italy

Giovanni E. Salvi

Department of Periodontology
School of Dental Medicine
University of Bern
Bern
Switzerland

Mariano Sanz

Faculty of Odontology
ETEP (Etiology and Therapy of Periodontal and
Peri-Implant Diseases) Research Group
Complutense University of Madrid
Madrid
Spain, and
Department of Periodontology
Faculty of Dentistry
Institute of Clinical Dentistry
University of Oslo
Oslo
Norway

Arne S. Schaefer

Department of Periodontology, Oral Medicine and Oral Surgery
Institute for Dental and Craniofacial Sciences
Charité–Universitätsmedizin
Berlin
Germany

Frank Schwarz

Department of Oral Surgery and Implantology
Centre for Dentistry and Oral Medicine
Frankfurt
Germany

Anton Sculean

Department of Periodontology
School of Dental Medicine
University of Bern
Bern
Switzerland

Jorge Serrano

ETEP (Etiology and Therapy of Periodontal and Peri-Implant Diseases) Research Group
Complutense University of Madrid
Madrid
Spain

Gregory J. Seymour

School of Dentistry
The University of Queensland
Brisbane
Australia

Dagmar Else Slot

Department of Periodontology
Academic Centre for Dentistry Amsterdam (ACTA)
University of Amsterdam and Vrije Universiteit
Amsterdam
Amsterdam
The Netherlands

Clark M. Stanford

University of Illinois at Chicago
College of Dentistry
Chicago
IL, USA

Franz J. Strauss

Clinic of Reconstructive Dentistry
University of Zurich
Zurich
Switzerland, and
Department of Conservative Dentistry
Faculty of Dentistry
University of Chile
Santiago
Chile

Jeanie E. Suvan

Unit of Periodontology
UCL Eastman Dental Institute
London
UK

Dimitris N. Tatakis

Division of Periodontology
Ohio State University
College of Dentistry
Columbus
OH
USA

Daniel S. Thoma

Clinic of Reconstructive Dentistry
University of Zurich
Zurich
Switzerland

Cristiano Tomasi

Department of Periodontology
Institute of Odontology
The Sahlgrenska Academy at University of Gothenburg
Gothenburg
Sweden

Maurizio S. Tonetti

Shanghai Jiao Tong University School of Medicine
and
Clinical Research Center of Periodontology and Oral and Maxillo-facial Implants, National Clinical Research Center of Oral Diseases and Medical Clinical Research Center
Shanghai 9th People Hospital
China, and
ERGOPerio (European Research Group on Periodontology)
Genova
Italy

Leonardo Trombelli

Research Centre for the Study of Periodontal and Peri-implant Diseases
University of Ferrara
Ferrara
Italy, and
Operative Unit of Dentistry
Azienda Unità Sanitaria Locale (AUSL)
Ferrara
Italy

Ubele van der Velden

Department of Periodontology
Academic Center for Dentistry Amsterdam (ACTA)
University of Amsterdam and Vrije Universiteit Amsterdam
Amsterdam
The Netherlands

Fridus van der Weijden

Department of Periodontology
Academic Centre for Dentistry Amsterdam (ACTA)
University of Amsterdam and Vrije Universiteit
Amsterdam
Amsterdam
The Netherlands

Fabio Vignoletti

Department of Periodontology
Faculty of Odontology
Complutense University of Madrid
Madrid
Spain

Jan L. Wennström

Department of Periodontology
Institute of Odontology
The Sahlgrenska Academy at University of Gothenburg
Gothenburg
Sweden

Preface

In 1983, Professor Jan Lindhe, University of Gothenburg, Sweden, published the first edition of *Clinical Periodontology*. This was only 2 years after the publication of a textbook on clinical periodontology in Scandinavian languages. It was a pioneer enterprise and began a new era in the study of periodontology. Up to this point, the profession was predominantly oriented towards a treatment philosophy that was based on *deductive thinking*, and very little scientific evidence had been presented.

In this light, the publication of a textbook that was based on *inductive thinking* and hypothesis testing was a true milestone and represented a novelty in teaching undergraduate and graduate students. As the field of clinical periodontology evolved, and more evidence arose from both clinical and pre-clinical studies, the textbook had to be revised on a regular basis. By and large, every 5 to 8 years a new edition of *Clinical Periodontology* was put together. With every edition, efforts were made to expand the circle of authors in order to obtain more information on evidence-based concepts. The textbook thus became the most internationally recognized source of information in the periodontal community.

About 20–30 years ago, implant dentistry had become an integral part of clinical periodontology. Hence, the fifth edition of *Clinical Periodontology* was substantially expanded to incorporate biological and clinical aspects of implant dentistry. As teeth and implants are to function together as separate or connected units in the same dentition, a profound knowledge of the biology of the tissues surrounding the tooth and the dental implant is of utmost importance. Owing to the large volume of new information, the fifth edition of the now titled *Clinical Periodontology*

and *Implant Dentistry* was split into two volumes, one on *basic concepts* and another on *clinical concepts*. This division into two volumes was maintained for the sixth edition and is also maintained for this, the seventh edition.

In the last 35 years, during which the textbook evolved into the most popular source of reference, periodontology and implant dentistry have become clinical disciplines based on sound scientific evidence. As a new classification of periodontal and peri-implant diseases and conditions emerged after a world workshop staged by the American Academy of Periodontology and the European Federation of Periodontology, it was time, again, to update the textbook.

In this edition, over 90% of the content has been thoroughly revised and condensed for better understanding. Some less essential chapters have been eliminated and others merged to make the text more cohesive. A new and younger generation of authors of international reputation have been invited to contribute. Moreover, the team of Editors has been enlarged to four.

It is our hope that *Lindhe's Clinical Periodontology and Implant Dentistry* remains the key book of reference to guide treatment planning according to sound biological and evidence-based principles rather than opinions based on trial and error philosophies.

Tord Berglundh
William V. Giannobile
Niklaus P. Lang
Mariano Sanz

March 2021

Part 1: Anatomy

- 1** Anatomy and Histology of Periodontal Tissues, 3
Dieter D. Bosshardt, Jan Lindhe, Niklaus P. Lang, and Maurício Araújo
- 2** Bone as a Living Organ, 50
Darnell Kaigler and William V. Giannobile
- 3** The Edentulous Ridge, 68
Maurício Araújo and Jan Lindhe
- 4** The Mucosa at Teeth and Implants, 86
Jan Lindhe, Tord Berglundh, Anton Sculean, and Niklaus P. Lang
- 5** Osseointegration, 103
Niklaus P. Lang, Tord Berglundh, and Dieter D. Bosshardt

Chapter 1

Anatomy and Histology of Periodontal Tissues

Dieter D. Bosshardt¹, Jan Lindhe², Niklaus P. Lang¹, and Maurício Araújo³

¹ Department of Periodontology, School of Dental Medicine, University of Bern, Bern, Switzerland

² Department of Periodontology, Institute of Odontology, The Sahlgrenska Academy at University of Gothenburg, Gothenburg, Sweden

³ Department of Dentistry, State University of Maringá, Maringá, Paraná, Brazil

Introduction, 3	Macroscopic anatomy, 35
Gingiva, 5	Microscopic anatomy, 37
Anatomy, 5	Blood supply of the periodontium, 41
Histology, 8	Lymphatic system of the periodontium, 46
Periodontal ligament, 26	Nerves of the periodontium, 47
Root cementum, 31	Acknowledgment, 49
Bone of the alveolar process, 35	

Introduction

This chapter provides a brief description of the characteristics of the normal periodontium. It is assumed that the reader has prior knowledge of oral embryology and histology.

The periodontium (peri = around, odontos = tooth) comprises the following tissues: (1) *gingiva*, (2) *periodontal ligament*, (3) *root cementum*, and (4) *alveolar bone proper* (Fig. 1-1). The latter lines the alveolus of the tooth and is continuous with the alveolar bone; on a radiograph it can be called *lamina dura*. The *alveolar process* that extends from the basal bone of the maxilla and mandible consists of the alveolar bone and the *alveolar bone proper*.

The main function of the periodontium is to attach the tooth to the jaw bone and to maintain the integrity of the surface of the masticatory mucosa of the oral cavity. The periodontal ligament, root cementum, and alveolar bone proper, may together be called “the attachment apparatus” or “the supporting tissues of the teeth”, constituting a developmental, biologic, and functional unit which undergoes certain changes with age and is, in addition, subjected to

morphologic changes related to functional alterations and alterations in the oral environment.

The development of the periodontal tissues occurs during the development and formation of teeth. This process starts early in the embryonic phase when cells from the neural crest (from the neural tube of the embryo) migrate into the first branchial arch. In this position, the neural crest cells form a band of *ectomesenchyme* beneath the epithelium of the stomatodeum (the primitive oral cavity). After the uncommitted neural crest cells have reached their location in the jaw space, the epithelium of the stomatodeum releases factors which initiate epithelial–ectomesenchymal interactions. Once these interactions have occurred, the ectomesenchyme takes the dominant role in the further development. Following the formation of the *dental lamina*, a series of processes are initiated (bud stage, cap stage, bell stage, and root development) which result in the formation of a tooth and its surrounding periodontal tissues, including the alveolar bone proper. During the cap stage, condensation of ectomesenchymal cells appears in relation to the dental epithelium (the dental organ), forming the *dental papilla* that gives rise to

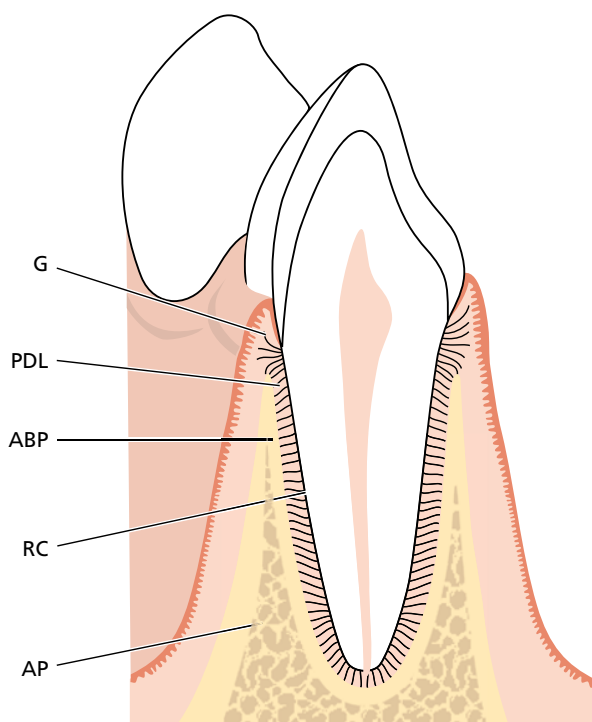

Fig. 1-1 A tooth and its periodontal tissues consisting of gingiva (G), periodontal ligament (PDL), alveolar bone proper (ABP), and root cementum (RC). AP, alveolar process.

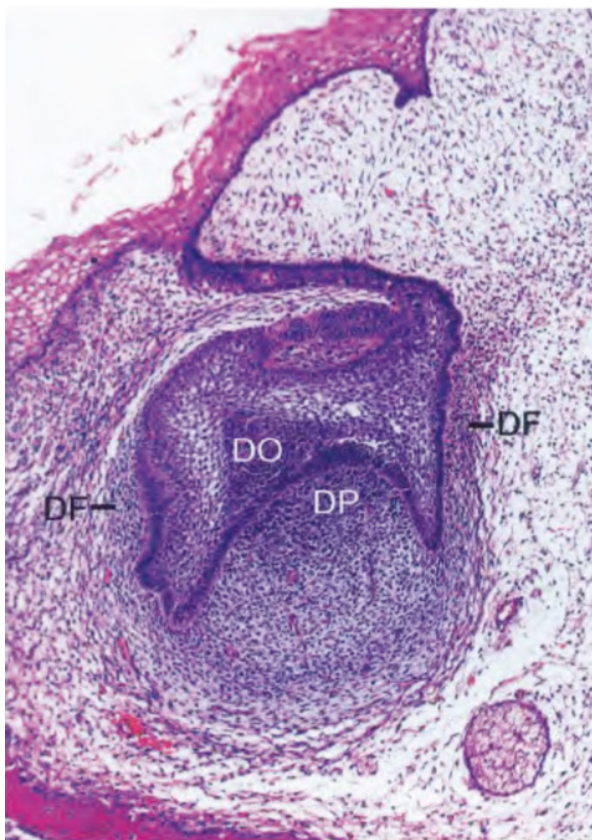

Fig. 1-2 Light micrograph of a tooth germ at the cap stage with the dental organ (DO), the dental papilla (DP), and the dental follicle (DF).

the dentin and the pulp, and the *dental follicle* that gives rise to the periodontal supporting tissues (Fig. 1-2). The decisive role played by the ectomesenchyme in this process is further established by the fact that the tissue of the dental papilla apparently also determines the shape and form of the tooth.

If a tooth germ in the bell stage of development is dissected and transplanted to an ectopic site (e.g. the connective tissue of the anterior chamber of the eye), the tooth formation process continues. The crown and the root are formed, and the supporting structures (i.e. cementum, periodontal ligament, and a thin lamina of alveolar bone proper) also develop. Such experiments document that all information necessary for the formation of a tooth and its attachment apparatus resides within the tissues of the dental organ and the surrounding ectomesenchyme. The dental organ is the formative organ of enamel, the dental papilla is the formative organ of the dentin-pulp complex, and the dental follicle is the formative organ of the attachment apparatus (cementum, periodontal ligament, and alveolar bone proper).

The development of the root and the periodontal supporting tissues follows that of the crown. Epithelial cells of the external and internal dental epithelium (the dental organ) proliferate in an apical direction, forming a double layer of cells called *Hertwig's epithelial root sheath*. The odontoblasts forming the dentin of the root differentiate from ectomesenchymal cells in the dental papilla under the inductive influence of the inner epithelial cells (Fig. 1-3). The dentin continues to form in an apical direction, producing the framework of the root. During formation of the root, the periodontal supporting tissues including the acellular extrinsic fiber cementum (AEFC) develop. Some of the events in cementogenesis are still unclear, but the following concept is now generally accepted.

At the start of root dentin formation, the inner cells of Hertwig's epithelial root sheath may synthesize and secrete enamel-related proteins, some of which belong to the amelogenin family. At the end of this process, the epithelial root sheath becomes fenestrated and ectomesenchymal cells from the dental follicle penetrate through these fenestrations and contact the root surface. The ectomesenchymal cells in contact with the root surface differentiate into cementoblasts and start to form cementoid. This cementoid represents the organic matrix of the cementum and consists of a ground substance and collagen fibers, which intermingle with collagen fibers in the not yet fully mineralized outer layer of the dentin. It is assumed that the cementum becomes firmly attached to the dentin through these fiber interactions followed by mineralization of this interface (Fig. 1-4). The formation of the CIFIC, which often covers the apical third of the dental roots, differs from that of AEFC

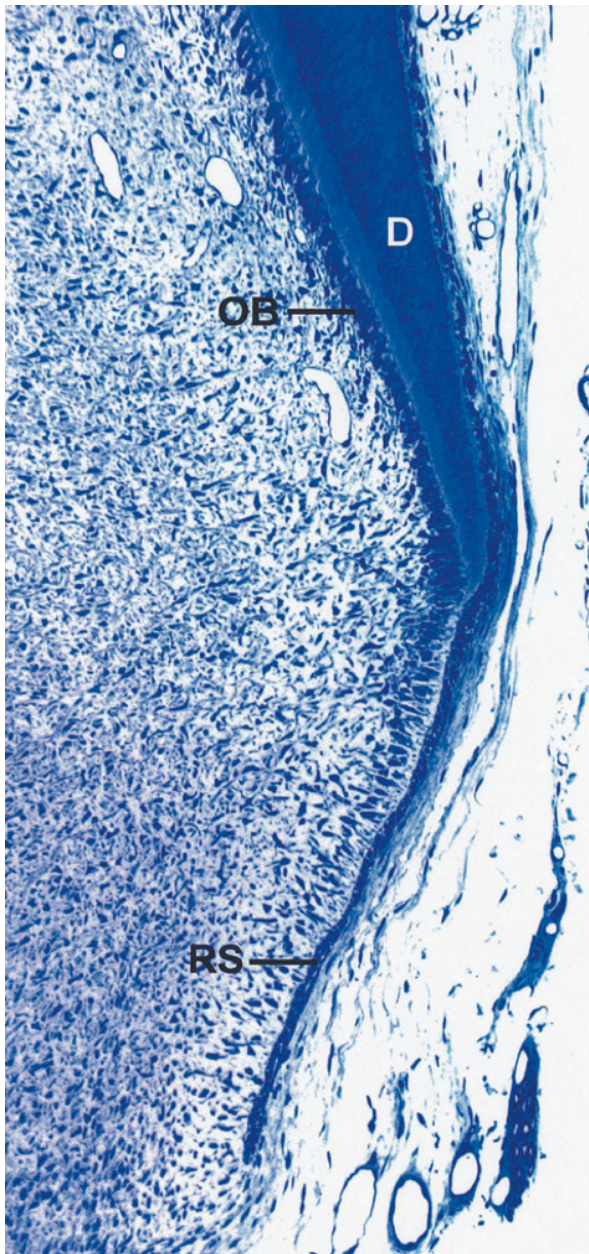

Fig. 1-3 Light micrograph illustrating the edge of a developing tooth root with the Hertwig's epithelial root sheath (RS), odontoblasts (OB), and dentin (D).

as some of the cementoblasts become embedded in the cementum.

The remaining parts of the periodontium are formed by ectomesenchymal cells from the dental follicle lateral to the cementum. Some of them differentiate into periodontal ligament fibroblasts and form the fibers of the periodontal ligament, while others become osteoblasts and form the alveolar bone proper in which the periodontal fibers are anchored. This bony structure has also been termed "*bundle bone*". In other words, the bundle bone is also an ectomesenchymal product. It is likely, but still not conclusively documented, that ectomesenchymal cells remain in the mature periodontium and take part in the turnover of this tissue.

Gingiva

Anatomy

The oral mucosa is continuous with the skin of the lips and the mucosa of the soft palate and pharynx. The oral mucosa consists of: (1) the *masticatory mucosa*, which includes the gingiva and the covering of the hard palate; (2) the *specialized mucosa*, which covers the dorsum of the tongue; and (3) the remaining part, called the *lining mucosa*.

The gingiva is that part of the masticatory mucosa which covers the alveolar process and surrounds the cervical portion of the teeth (Fig. 1-5). It consists of an epithelial layer and an underlying connective tissue layer called the *lamina propria*. The gingiva obtains its final shape and texture in conjunction with eruption of the teeth.

In the coronal direction, the coral pink gingiva terminates in the *free gingival margin*, which has a scalloped outline. In the apical direction, the gingiva is continuous with the loose, darker red *alveolar mucosa* (lining mucosa) from which the gingiva is separated by a usually easily recognizable border called either the mucogingival junction, sometimes termed the mucogingival line (Fig. 1-5, arrows). As the hard palate and maxillary alveolar process are covered by a keratinizing mucosa of similar clinical appearance, no mucogingival junction is macroscopically recognizable (Fig. 1-6).

Two parts of the gingiva may be identified (Fig. 1-7): (1) the free gingiva and (2) the attached gingiva. The free gingiva is coral pink, has a dull surface and a firm consistency. It comprises the gingival tissue at the vestibular and lingual/palatal aspects of the teeth. On the vestibular and lingual sides of the teeth, the free gingiva extends from the gingival margin in an apical direction to a structure named *free gingival groove*, which is only observable in approximately one-third of the cases. The attached gingiva is demarcated by the mucogingival junction in the apical direction.

The free gingival margin is often rounded in such a way that a small invagination or sulcus is formed between the tooth and the gingiva. When a periodontal probe is inserted into this invagination and, further apically, towards the cemento-enamel junction (CEJ), the gingival tissue is separated from the tooth and a "*gingival pocket*" or "*gingival crevice*" is artificially opened (Fig. 1-8). Thus, in clinically healthy gingiva, there is in fact no "*gingival pocket*" or "*gingival crevice*" present, but the gingiva is in close contact with the enamel surface. After complete tooth eruption, the free gingival margin is located on the enamel surface approximately 1.5–2 mm coronal to the CEJ.

The shape of the *interdental gingiva* (the *interdental papilla*) is determined by the contact relationships between the teeth, the width of the approximal tooth

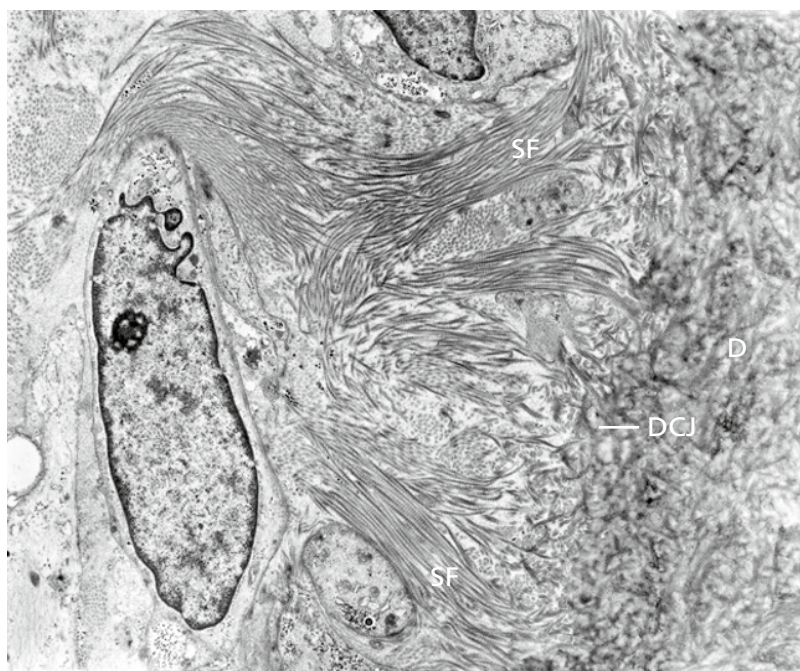

Fig. 1-4 Transmission electron micrograph illustrating the attachment of the future Sharpey's fibers (SF) to the root dentin (D) at a time where the mineralization has reached the dentinocemental junction (DCJ).



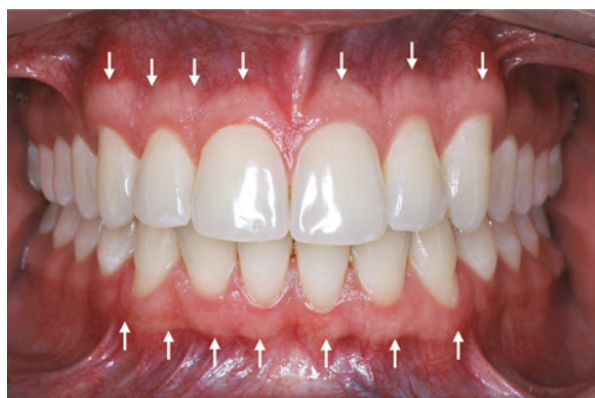

Fig. 1-5 Frontal view of the masticatory and lining mucosa. The arrows indicate the mucogingival junction, sometimes also called the mucogingival line.

surfaces, and the course of the CEJ. In anterior regions of the dentition, the interdental papilla is of pyramidal shape (Fig. 1-9a), while in the molar regions, the papillae are flatter in the buccolingual direction (Fig. 1-9b). Due to the presence of interdental papillae, the free gingival margin follows a more or less accentuated, scalloped course through the dentition.

The interdental region in premolar and molar teeth has two papillae, a vestibular (VP) and a lingual/palatal (LP) papilla, separated by the col region. The col region is lined by a thin non-keratinized epithelium (Fig. 1-10). This epithelium has many features in common with the junctional epithelium.

The attached gingiva is demarcated in the coronal direction by the free gingival groove (Fig. 1-11) or, when such a groove is not present, by a horizontal plane placed at the level of the CEJ. In clinical



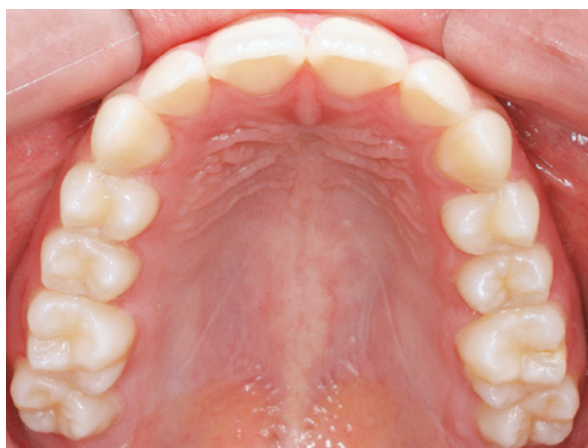

Fig. 1-6 Masticatory mucosa lining the hard palate. There is no mucogingival line present in the palate, because the hard palate and the maxillary alveolar process are covered by the same type of masticatory mucosa.

examinations, it was observed that a free gingival groove is only present in about 30–40% of adults. The free gingival groove is often most pronounced on the vestibular aspect of the teeth, occurring most frequently in the incisor and premolar regions of the mandible, and least frequently in the mandibular molar and maxillary premolar regions.

The attached gingiva extends in the apical direction to the mucogingival junction, where it becomes continuous with the alveolar (lining) mucosa. It is of firm texture, coral pink in color, and often shows small depressions on the surface. The depressions, called "stippling", give the appearance of orange peel. The gingiva is firmly attached to the underlying alveolar bone and cementum by connective